

NOTES

inventing the future of surgery

Silvana Perretta, M.D.

Professor of surgery, Department of Digestive & Endocrine Surgery

IRCAD

University of Strasbourg

France

Disruptive innovation

An innovation that creates a new market by applying a different set of value which ultimately and ... unexpectedly overtakes an existing market

“The abolishment of pain in surgery is a chimera.
It is absurd to go on seeking it...
Knife and pain are two words in surgery that must
forever be associated in the consciousness of the patient”

Dr. Alfred Velpeau, French surgeon, 1839.

“ We can surely never hope to see the craft of surgery
made much more perfect than it is today.
We are at the end of a chapter ”

1930, Berkeley G.A. Moynihan

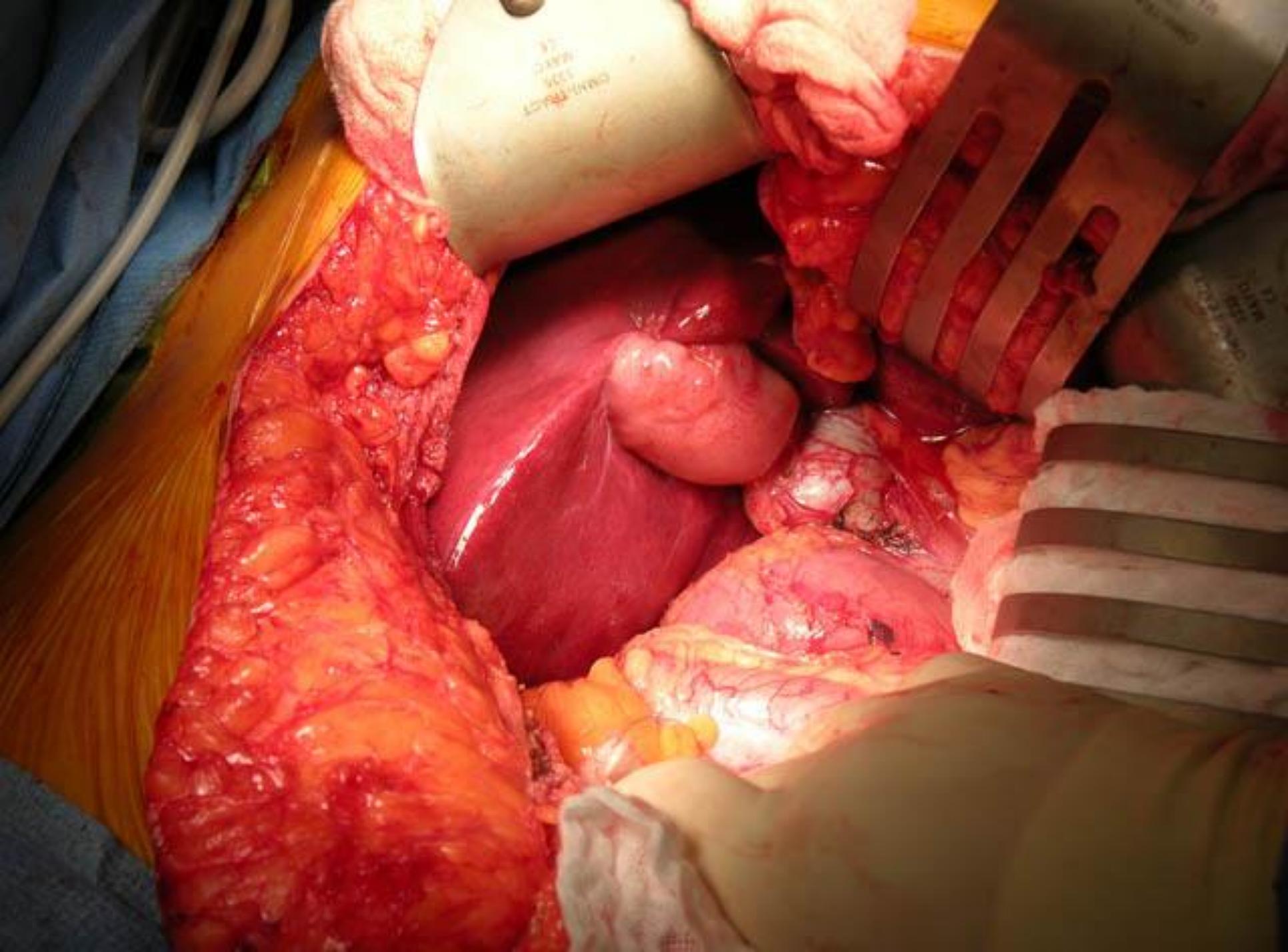

Minimal Access Surgery

1886

1987

2010



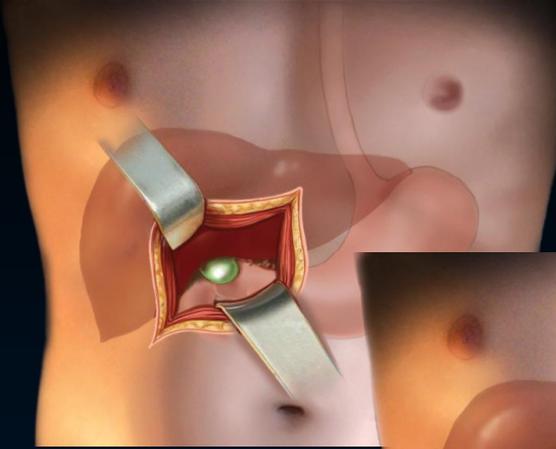

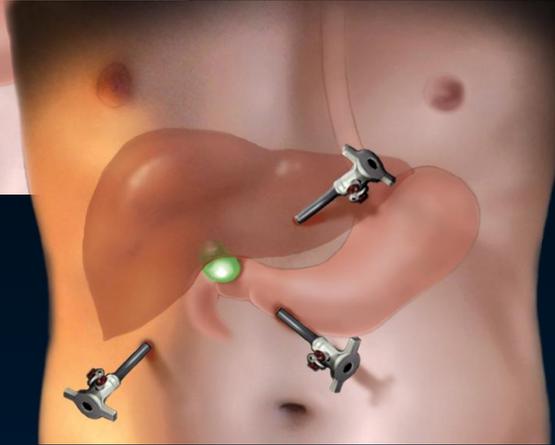

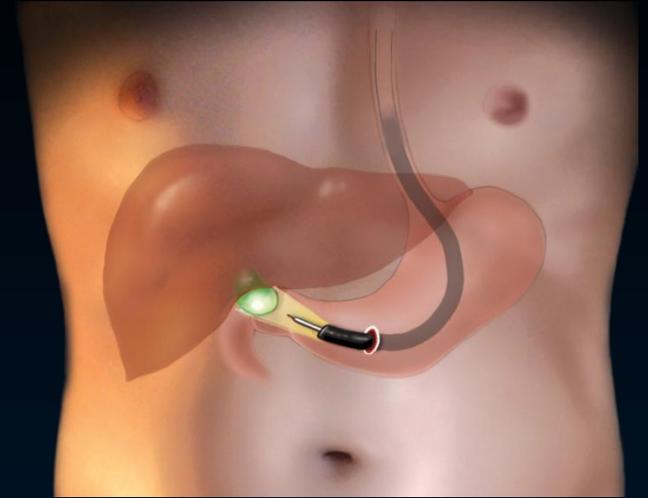

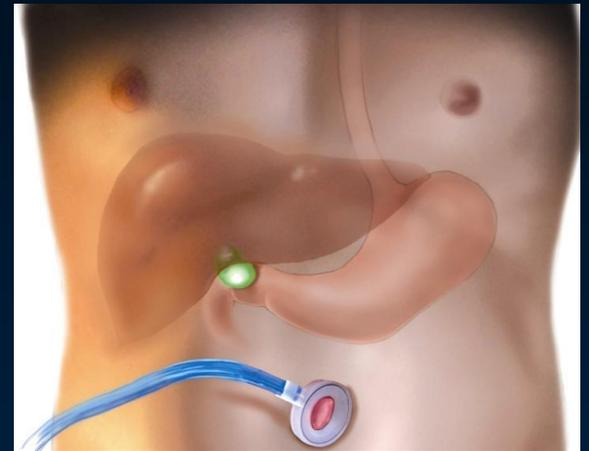

What is N.O.T.E.S.™ ?

Natural Orifice Transluminal Endoscopic Surgery

White Paper 2005
ASGE & SAGES

*...The natural orifices may provide the entry point for surgical interventions in the peritoneal cavity, **thereby avoiding abdominal wall incisions...***

NOTES : NO SCAR surgery



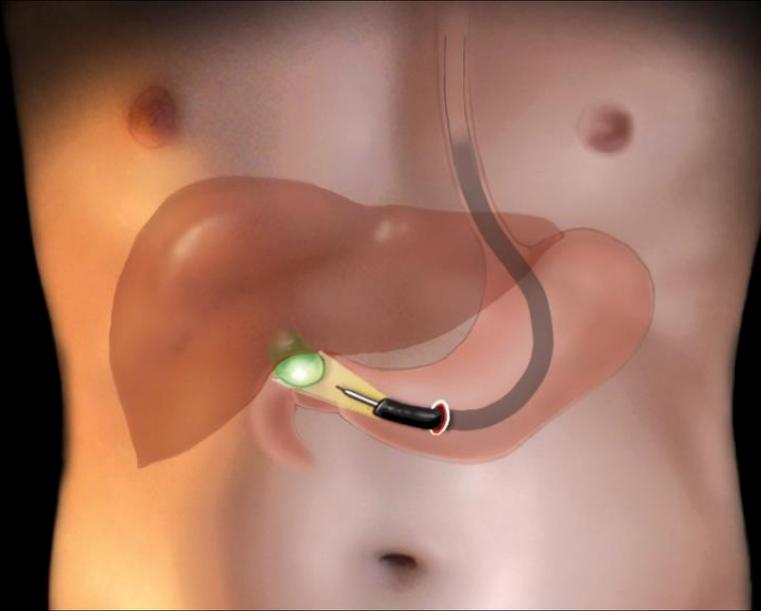

- No abdominal wall incision
 - scars
 - wound infection
 - incisional hernias
- Less physiologic stress ?
- Faster recovery ?

Optimal site for peritoneal access

Organ retraction

Triangulation

Tissue approximation

Control of intra-operative complications

N.O.T.E.S: Challenges



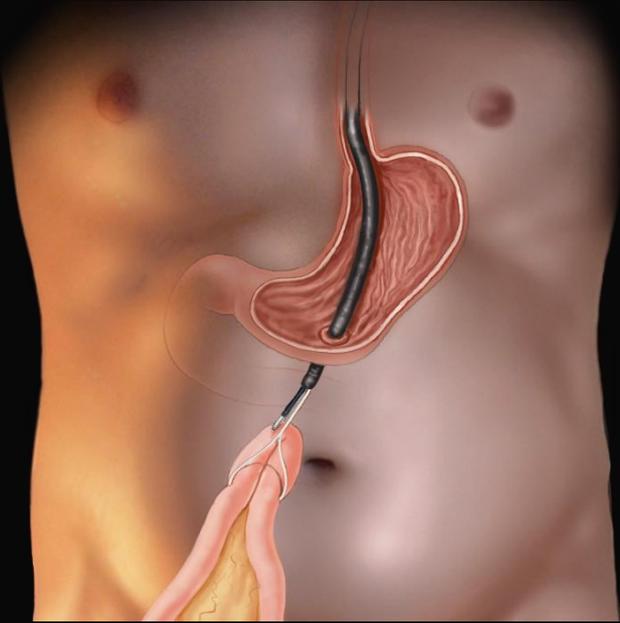

1. Access & closure
2. Exposure-retraction
3. Instrumentation
4. Training

Access to the peritoneal cavity

Single or Combined

Transvaginal

Transcolonic

Transgastric

Transvesical

Techniques of access

Closure: **ZERO** tolerance

Transgastric Access



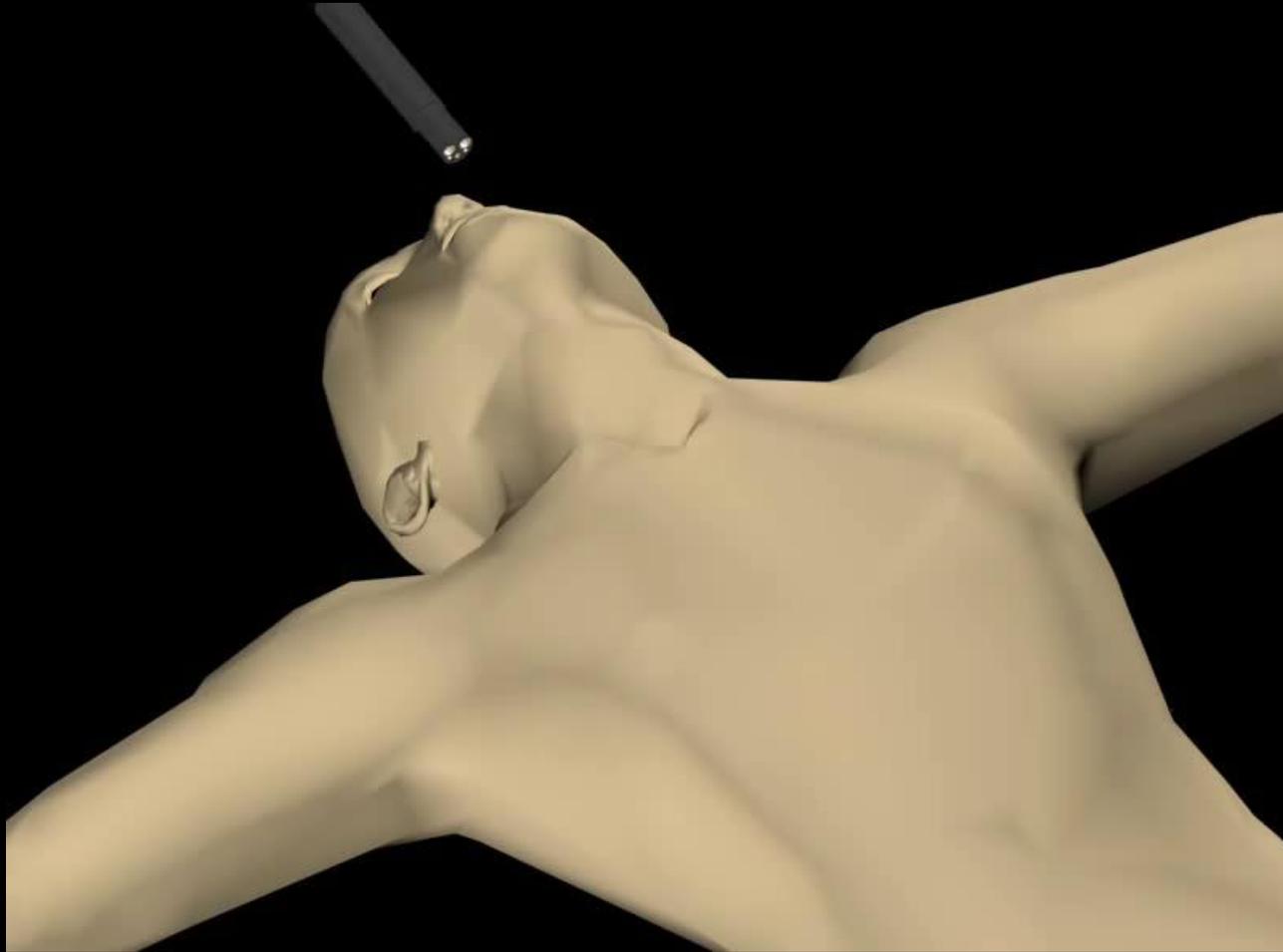

Transgastric Access

1. Techniques of Gastrotomy

Free Cut

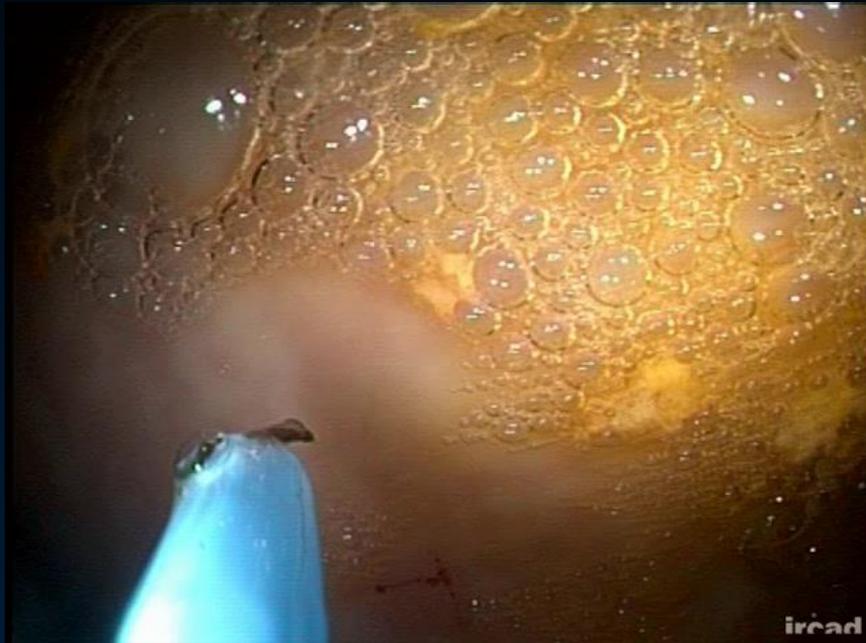

PEG + Balloon Dilatation



Transgastric Access

1. Techniques of Gastrotomy



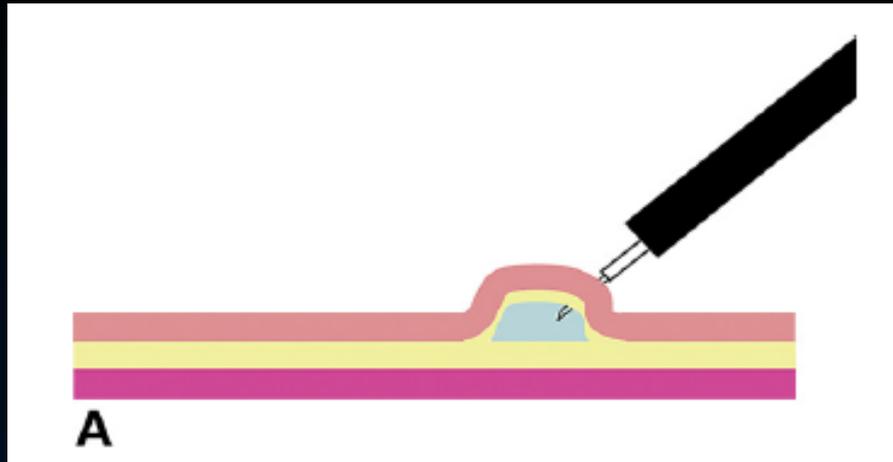

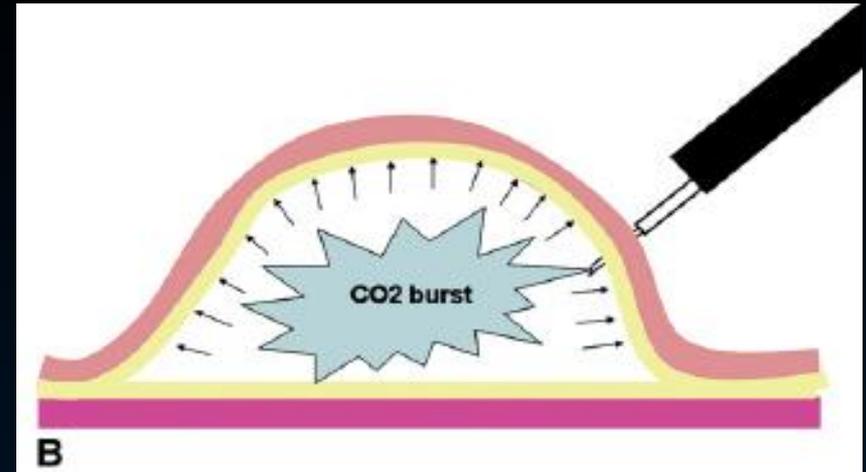

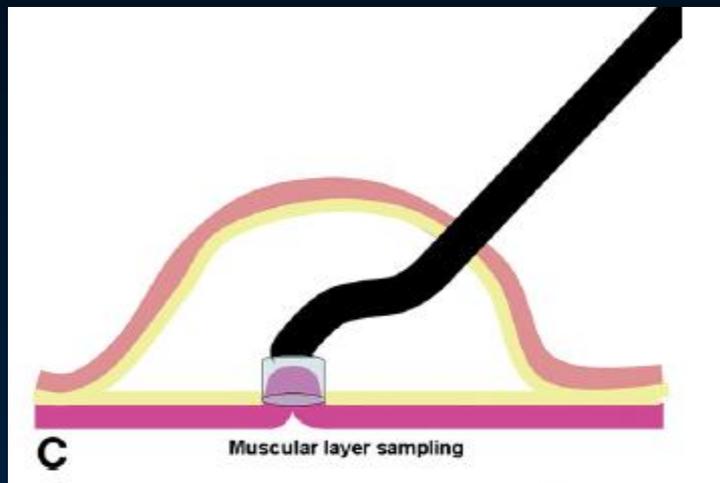

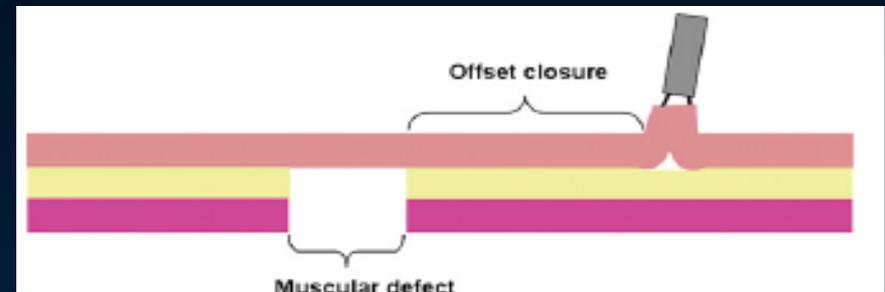

Sumiyama et al. *Gastrointest Endosc* 2007

Techniques of Closure

Technology	Author	Year
Endoclips	Kaloo	2004
	Raju	2006
	Pai	2006
Suturing	Hu	2005
NDO plic.	McGee	2007
Occluder	Perretta	2007
T- Fasteners	Sumiyama	2007
Plugs	Clos	2007
G-Prox	Swanstrom	2007
Gastrotomy Tube	McGee	2008
Stapler	Meireles	2008

Closure techniques

Ideal closure...

Effective and safe:

- Under vision
- Select bite + select suture
- Good tissue approximation
- Intracorporeal reload
- Easy to use
- Cost effective



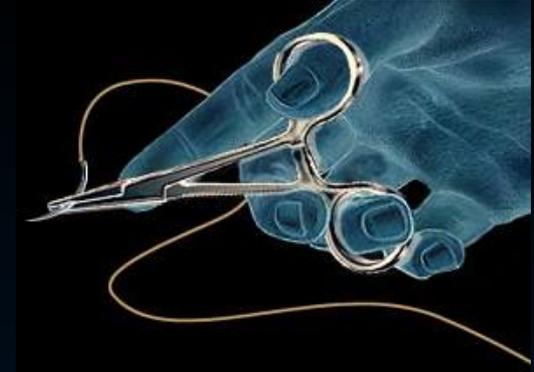

Transgastric Access

2. Techniques Gastrotomy Closure

1. Endoclips (Olympus, Boston...)

1 endoscope



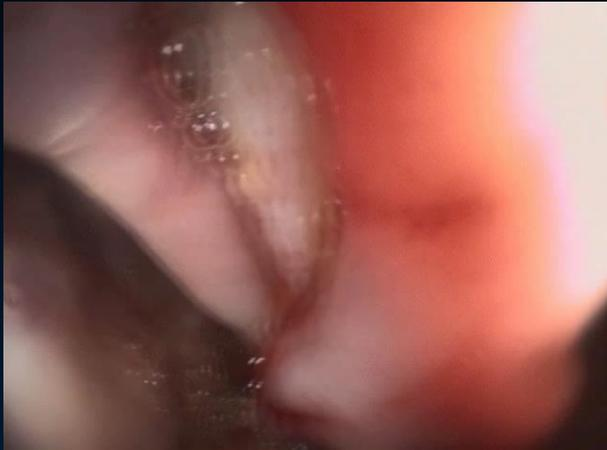

2 endoscopes



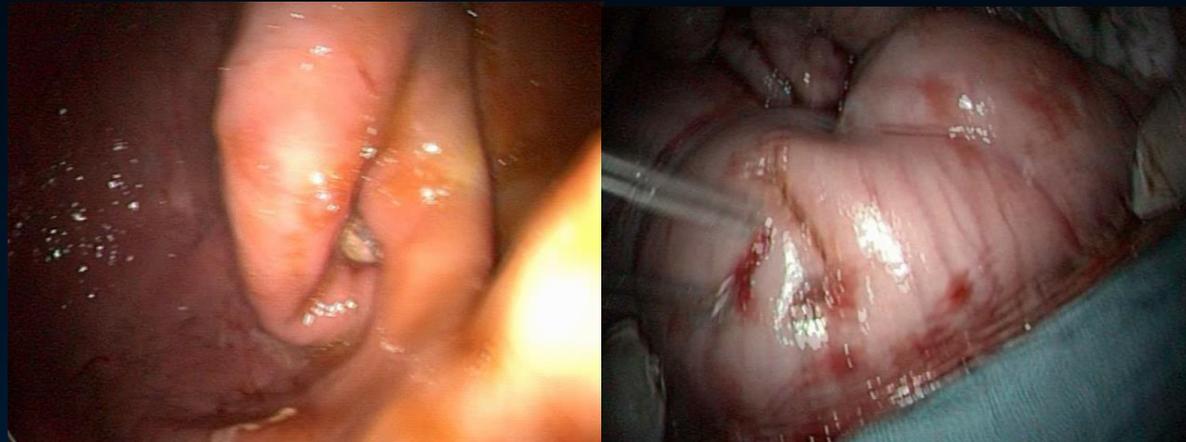

Transgastric Access

2. Techniques Gastrotomy Closure

OTSC clip



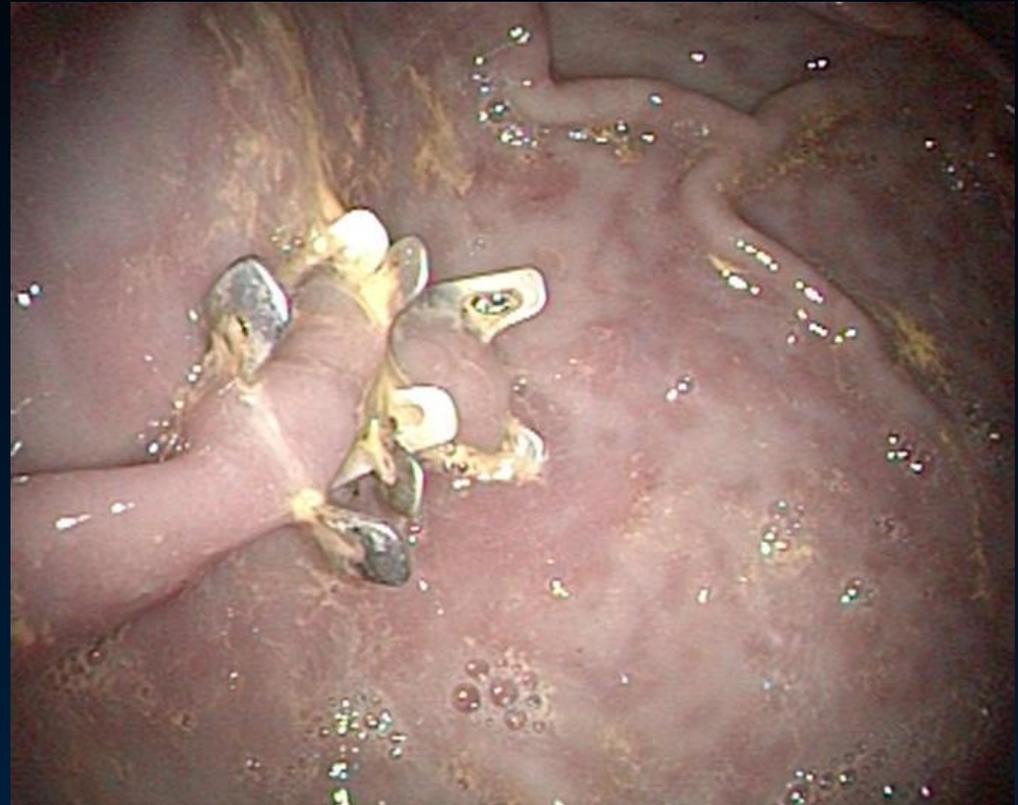

Transgastric Access

2. Techniques Gastrotomy Closure

Occluder



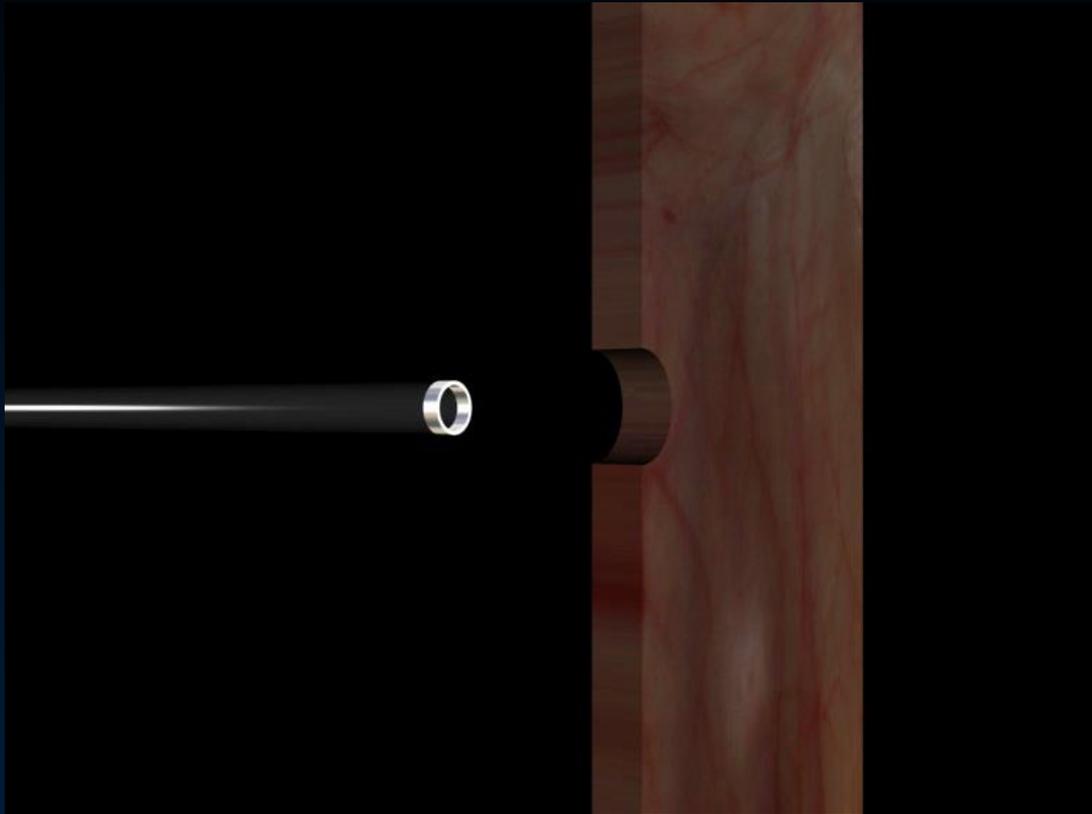

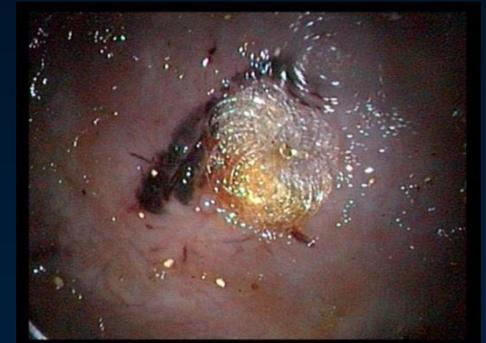

Closure techniques

2. Techniques Gastrostomy Closure

Sumiyama et al Gastrointest Endosc 2007.

Trans-gastric access

Access Techniques : T-bars

Technique AVEUGLE : ultrason endoscopique



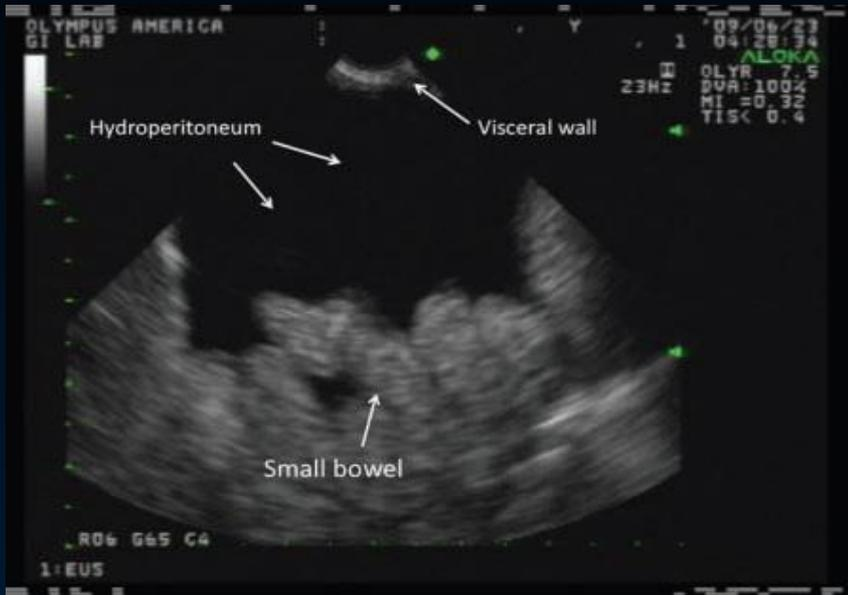

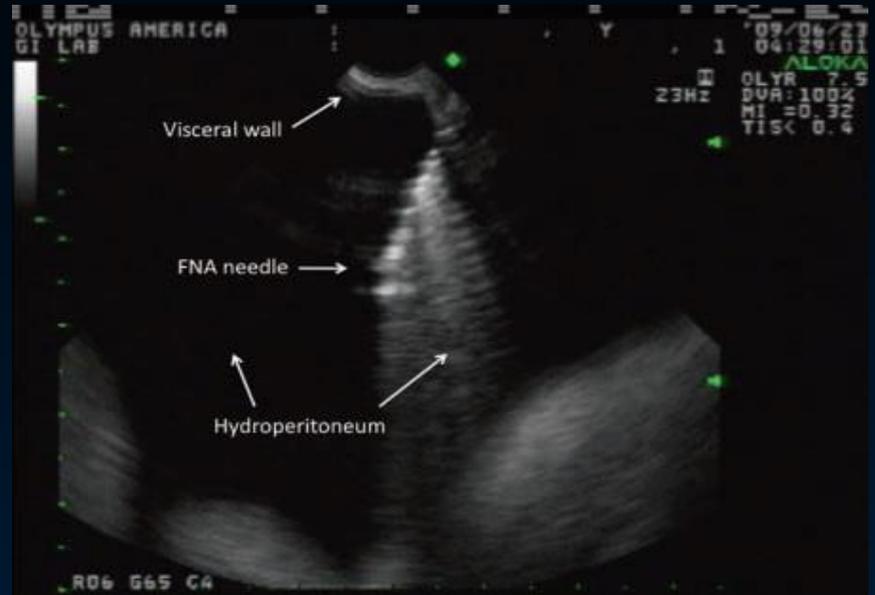

Elmunzer et al. Surgical Innovation 2010

Closure techniques

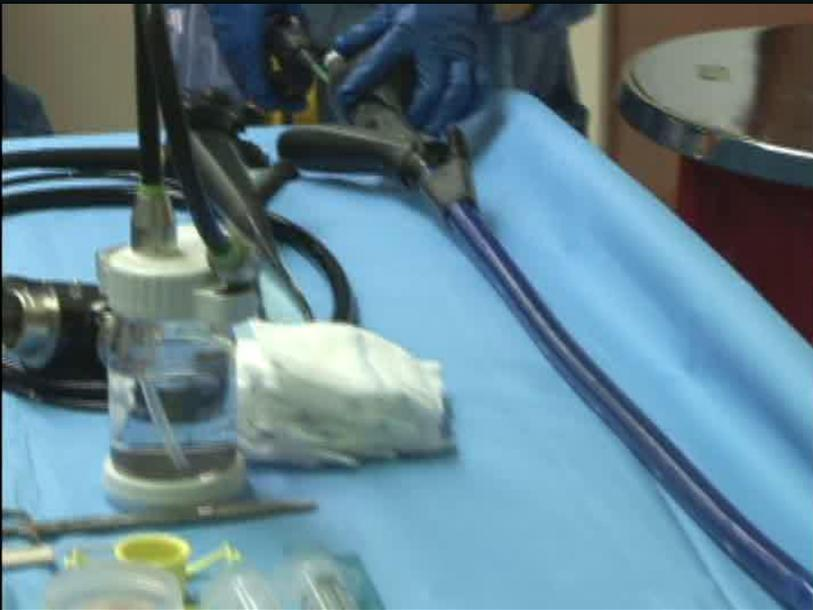

G-Prox™ USGI

Power Medical Intervention



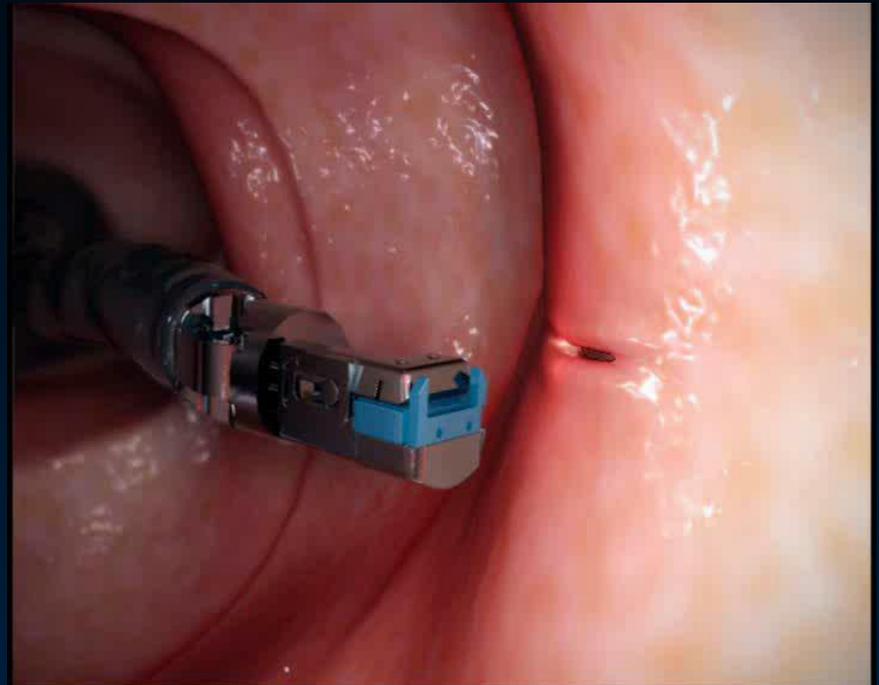

Overstitch

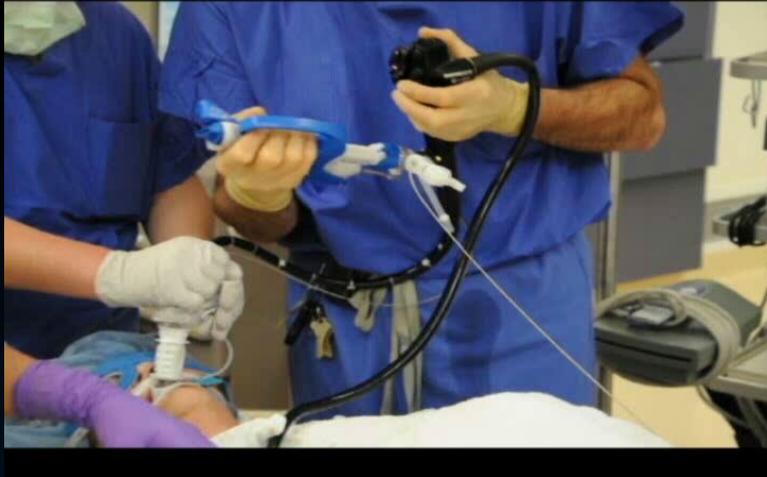

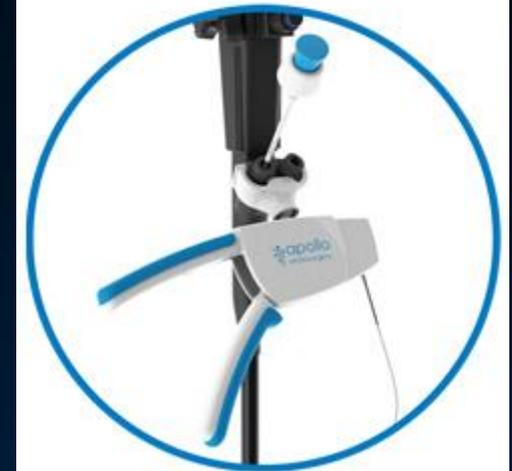

Closure techniques



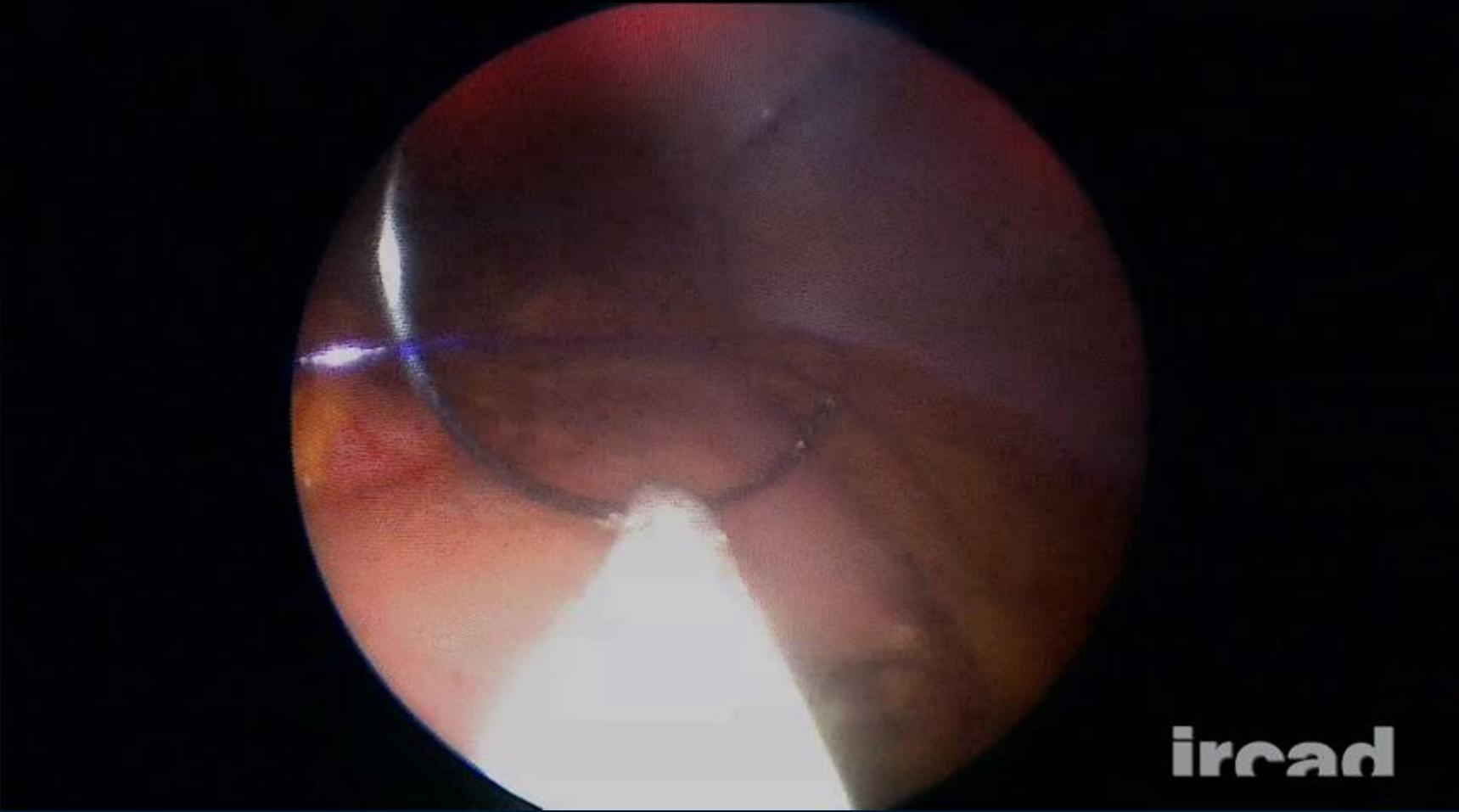

ircad

ircad



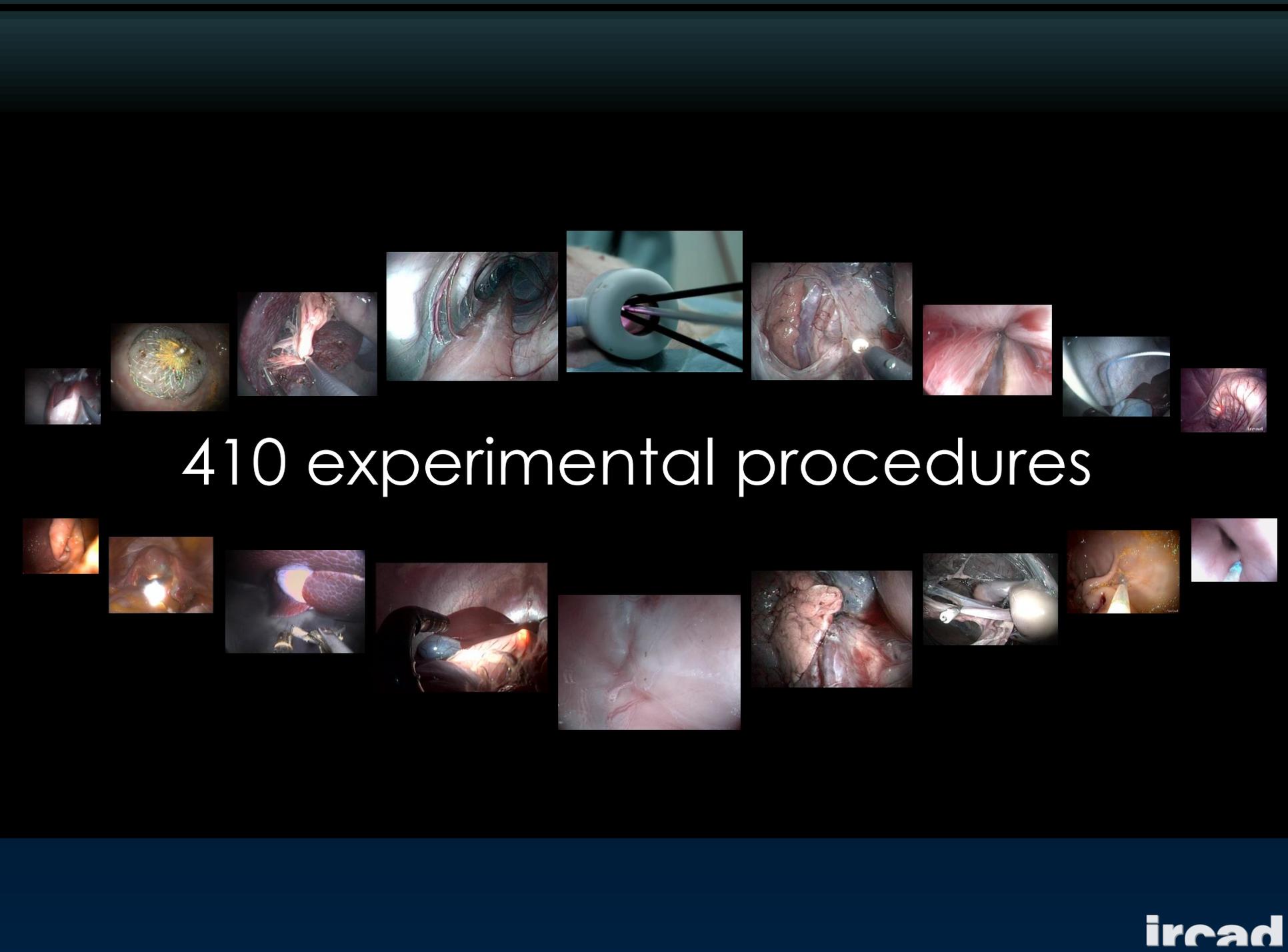

410 experimental procedures



Vaginal

ACCESS

Transvaginal Surgery



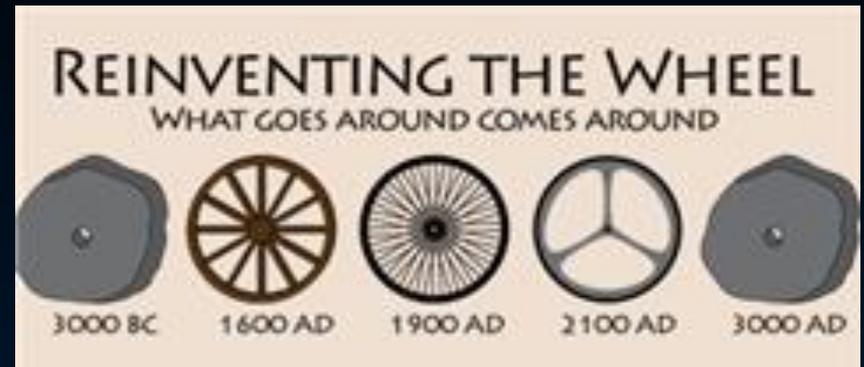

ТРАНСВАГИНАЛЬНЫЙ ДОСТУП

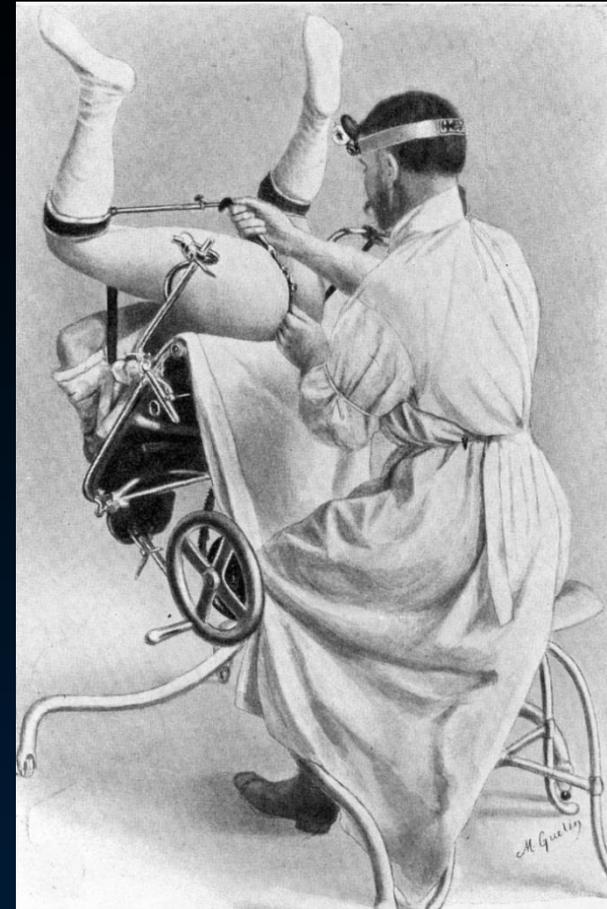

Д.О. Отт
«Оперативная гинекология» (1914)

Vaginal surgery.....no news

- ✓ Genital prolapse
- ✓ Stress incontinence
- ✓ Vaginal hysterectomy
- ✓ Abnormal anatomy (vaginal septum, ...)
- ✓ Endoscopy (culdoscopy, hysteroscopy, fertiloscopy)
- ✓ First vaginal appendectomy (1949) !!!
- ✓ D & C
- ✓ Delivery
 - Episiotomy

NOTES transvaginal Cholecystectomy

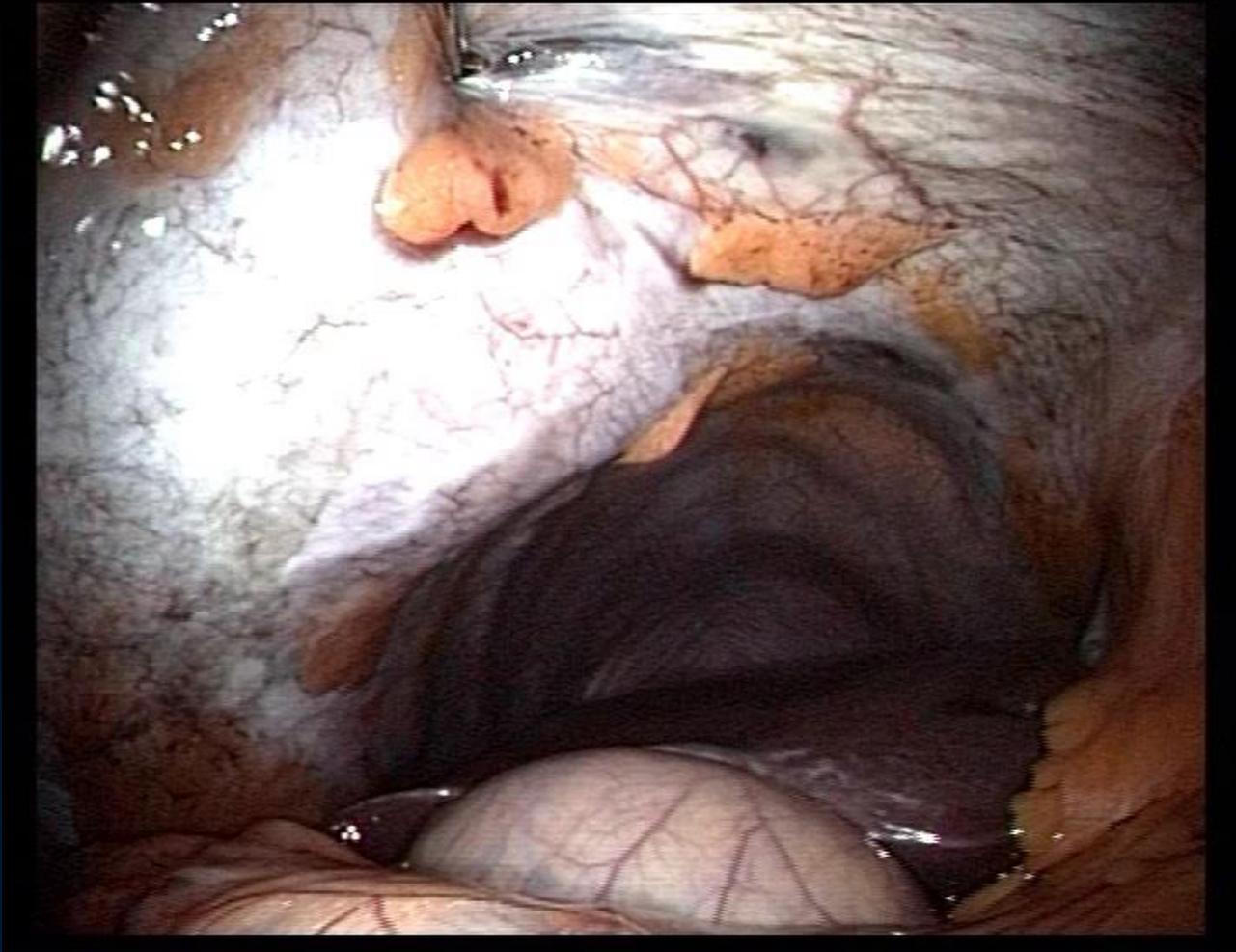

NOTES hybrid transvaginal technique

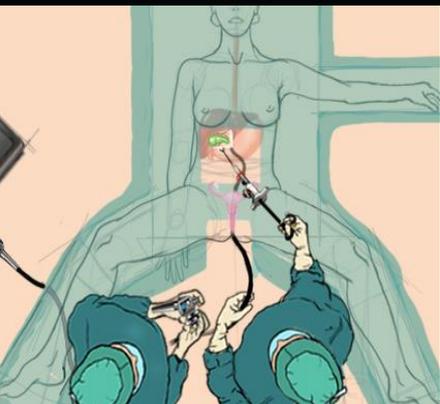

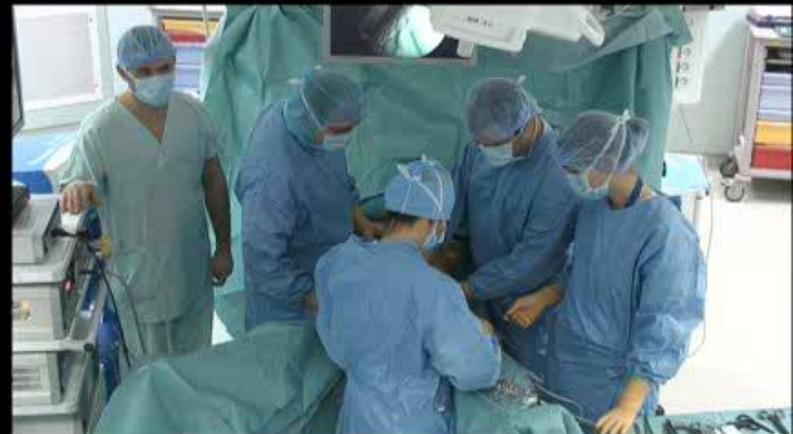

ircad

Evolution of the technique

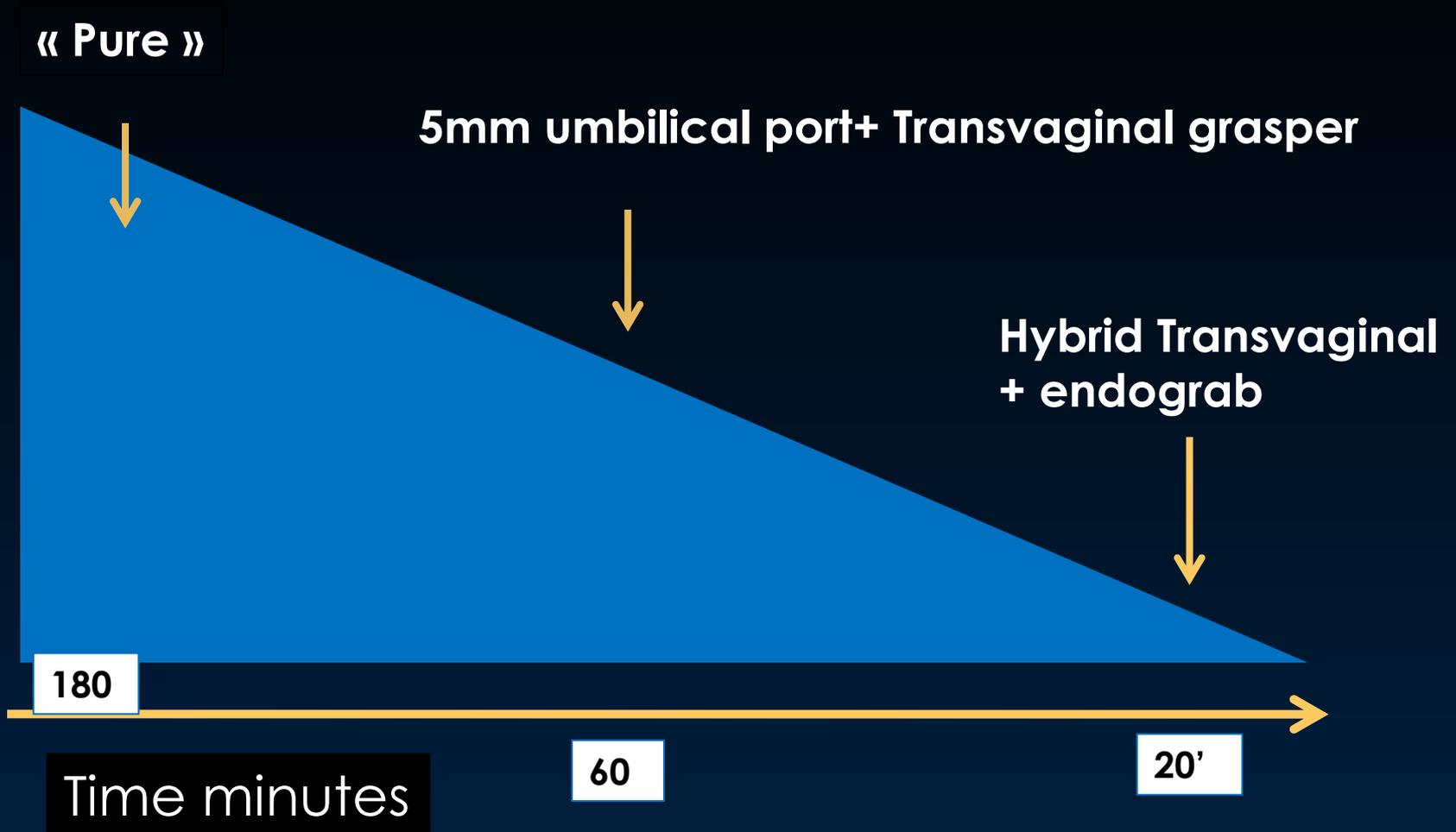

Transvaginal cholecystectomy - laparoscopy

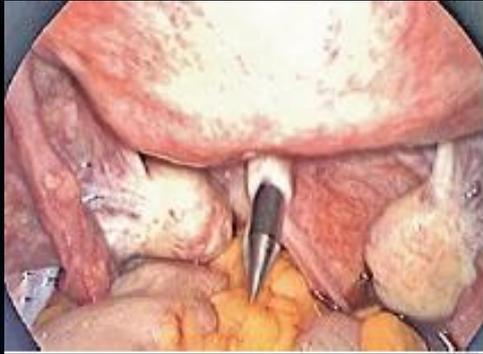

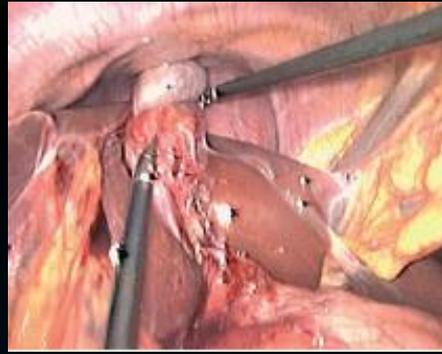

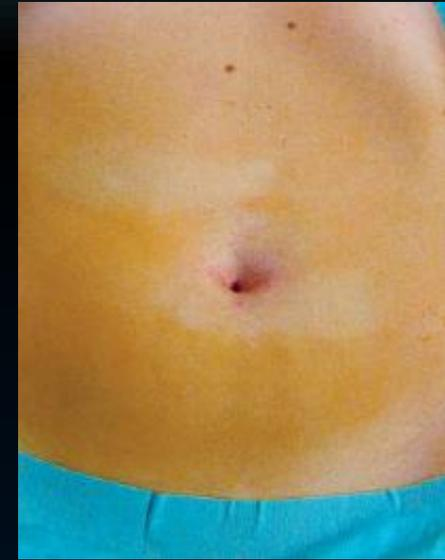

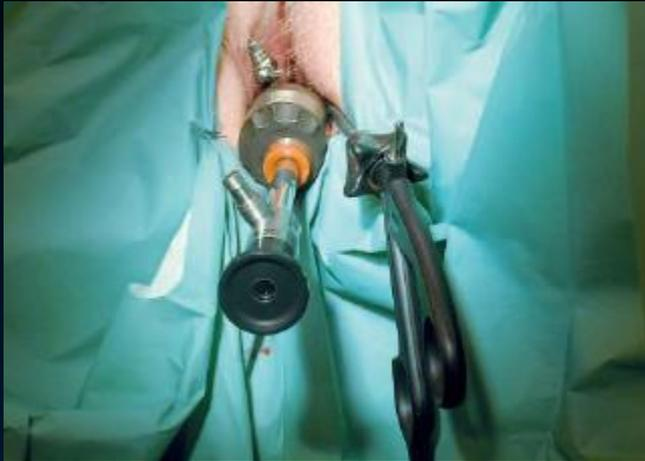

C. Zornig, et al. Endoscopy 2009

German NOTES Registry: more than 1000 patients registered with transvaginal laparoscopic procedures



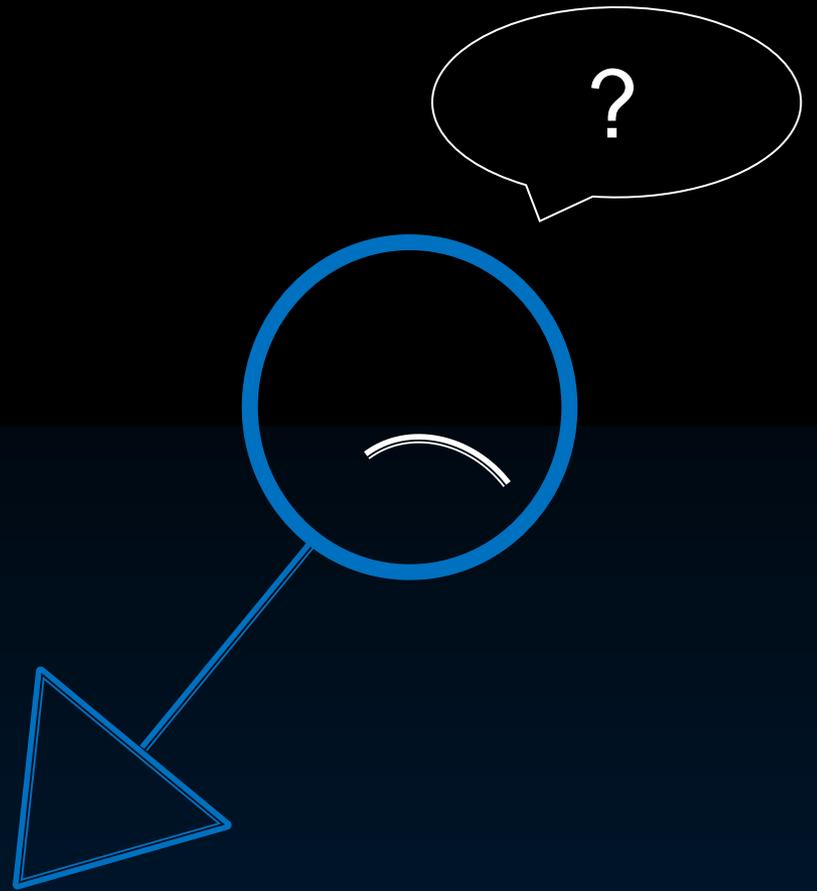

Transgastric cholecystectomy



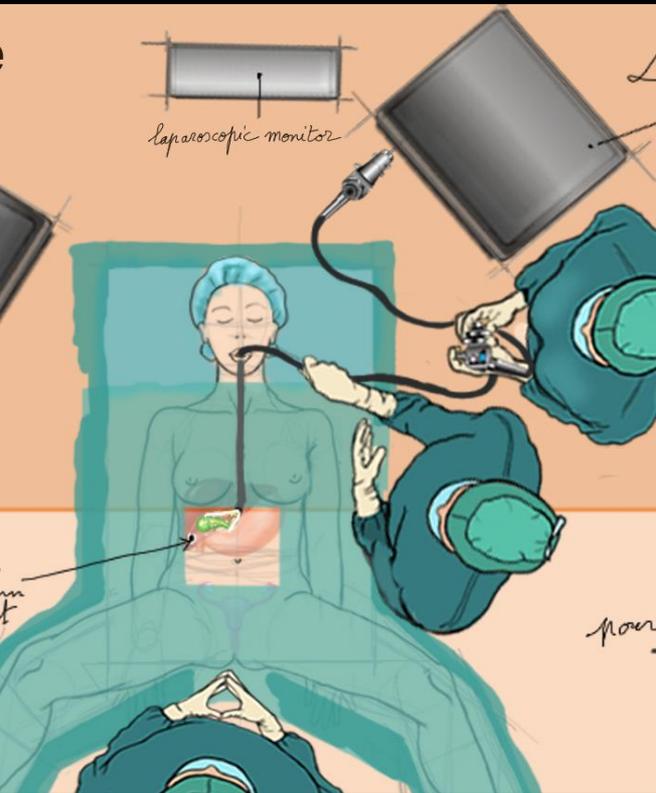

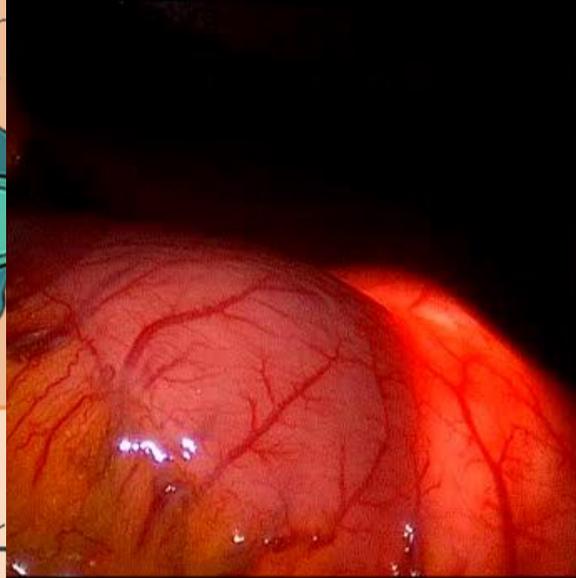

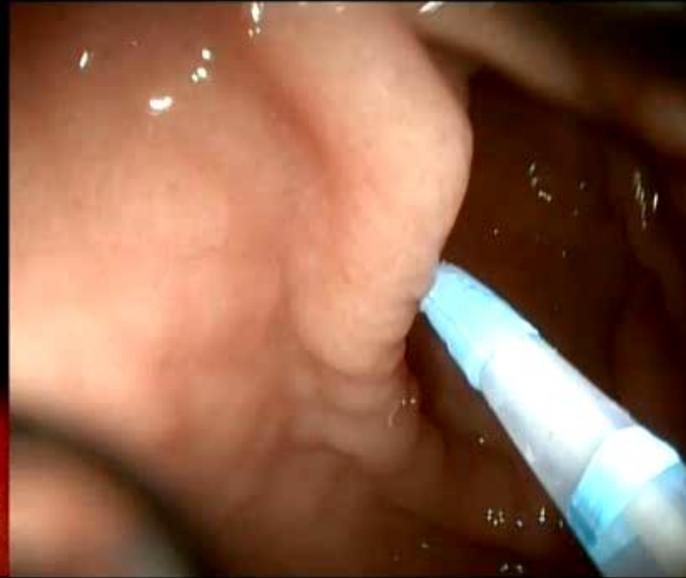

ircad

NOTES : Challenges

Transgastric access



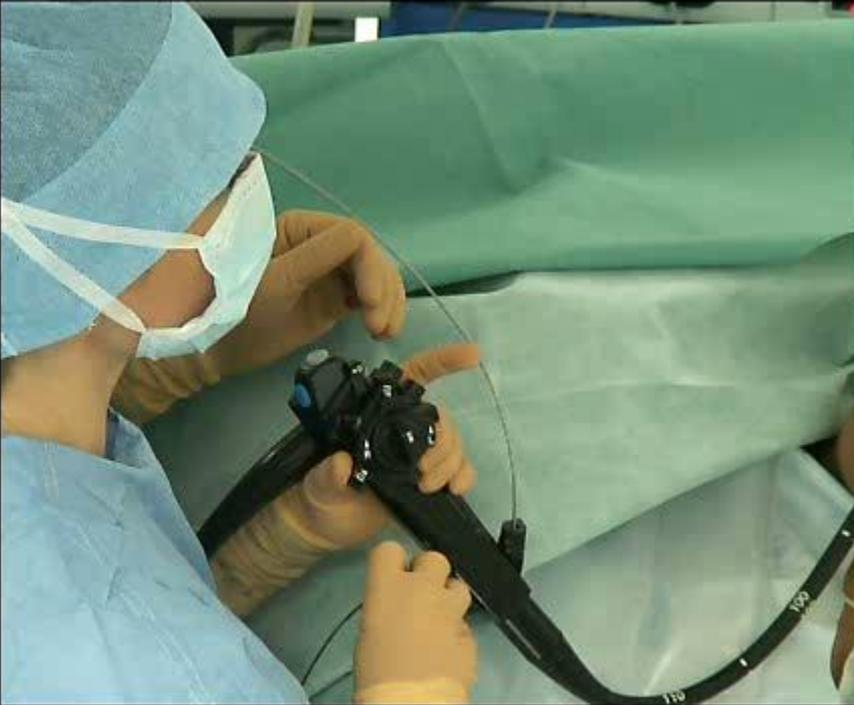

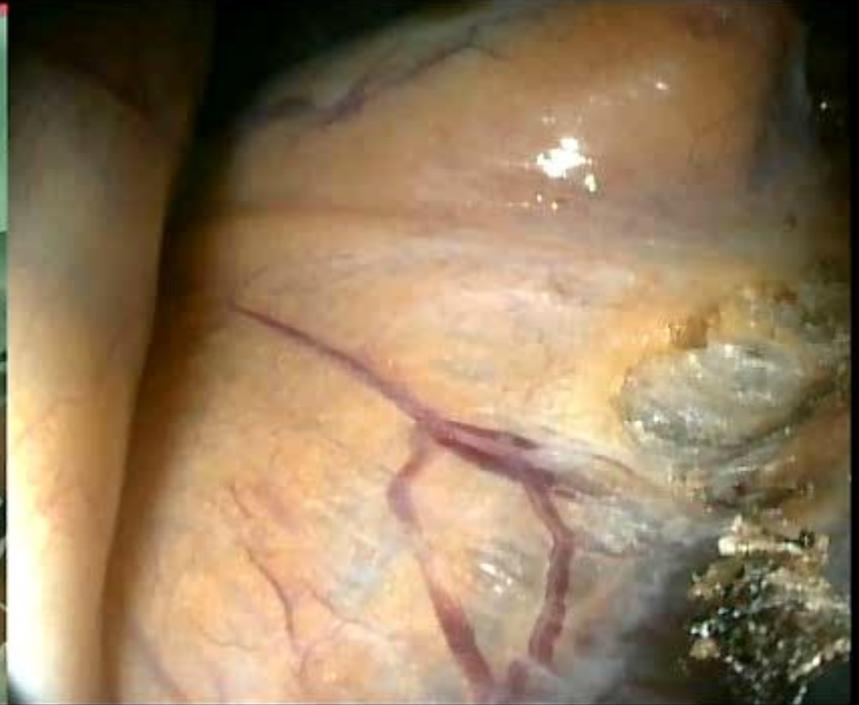

ircad

Ergonomics

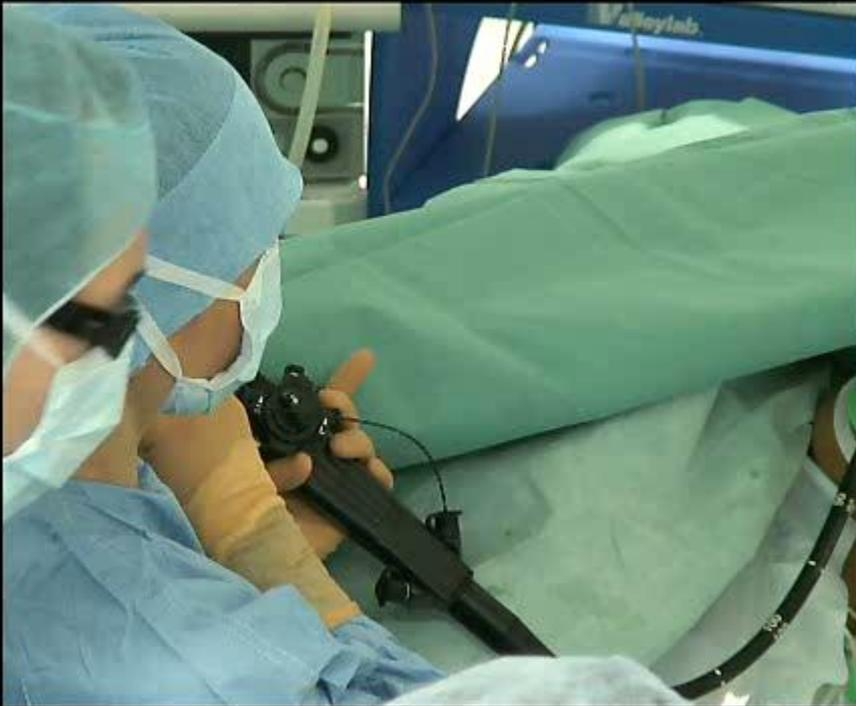

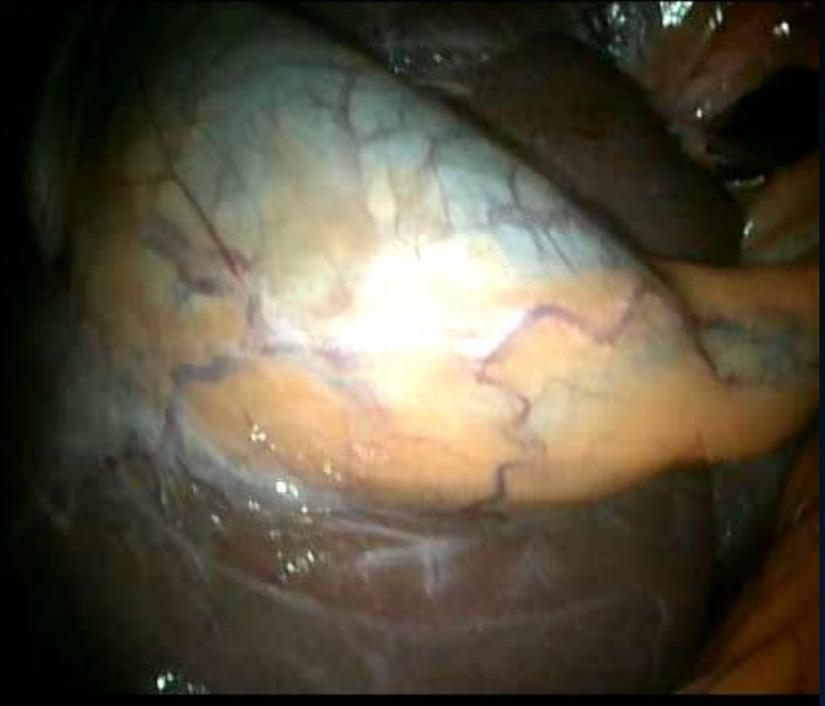

ircad

Laparoscopic cholecystectomy



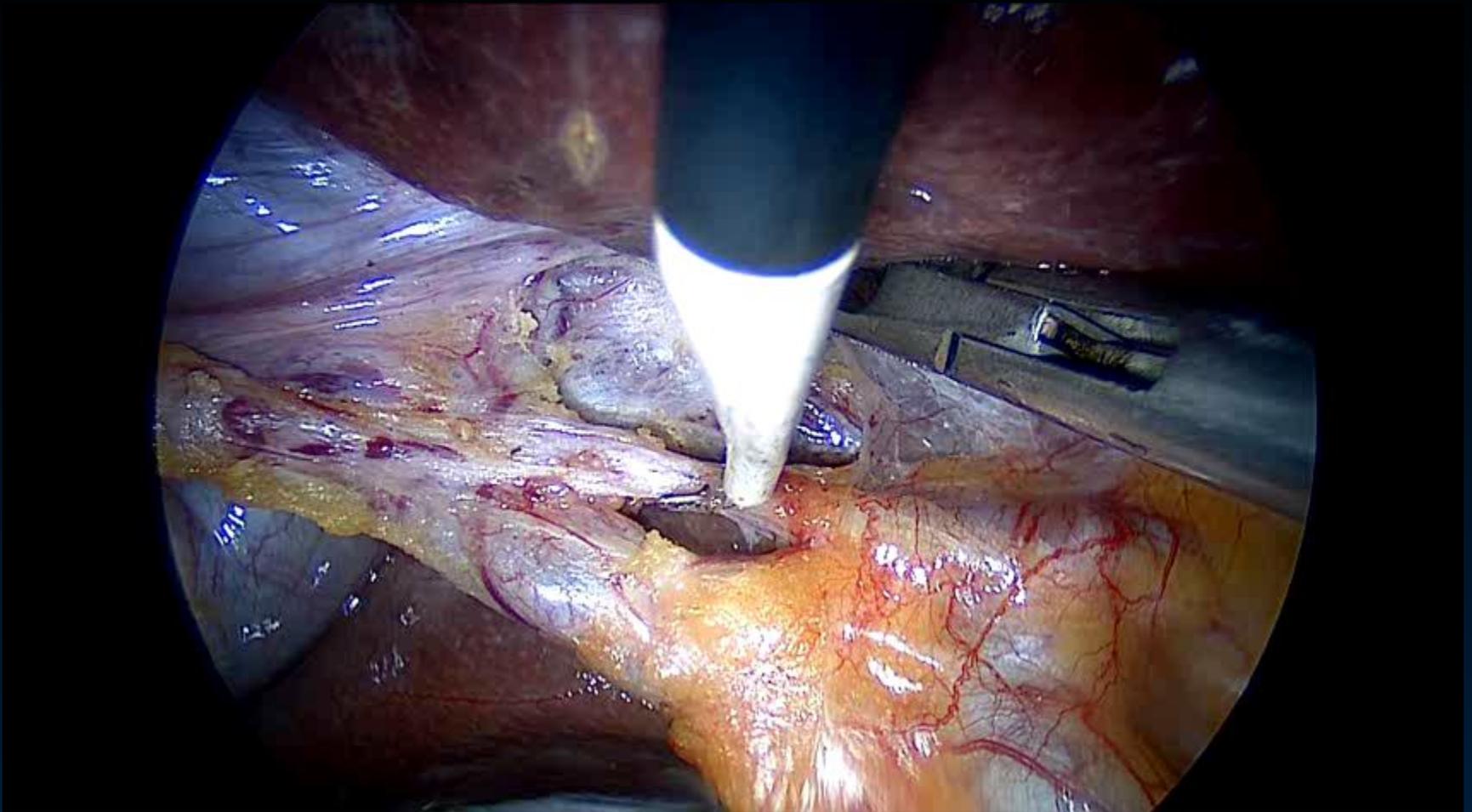

Transgastric Hybrid Cholecystectomy



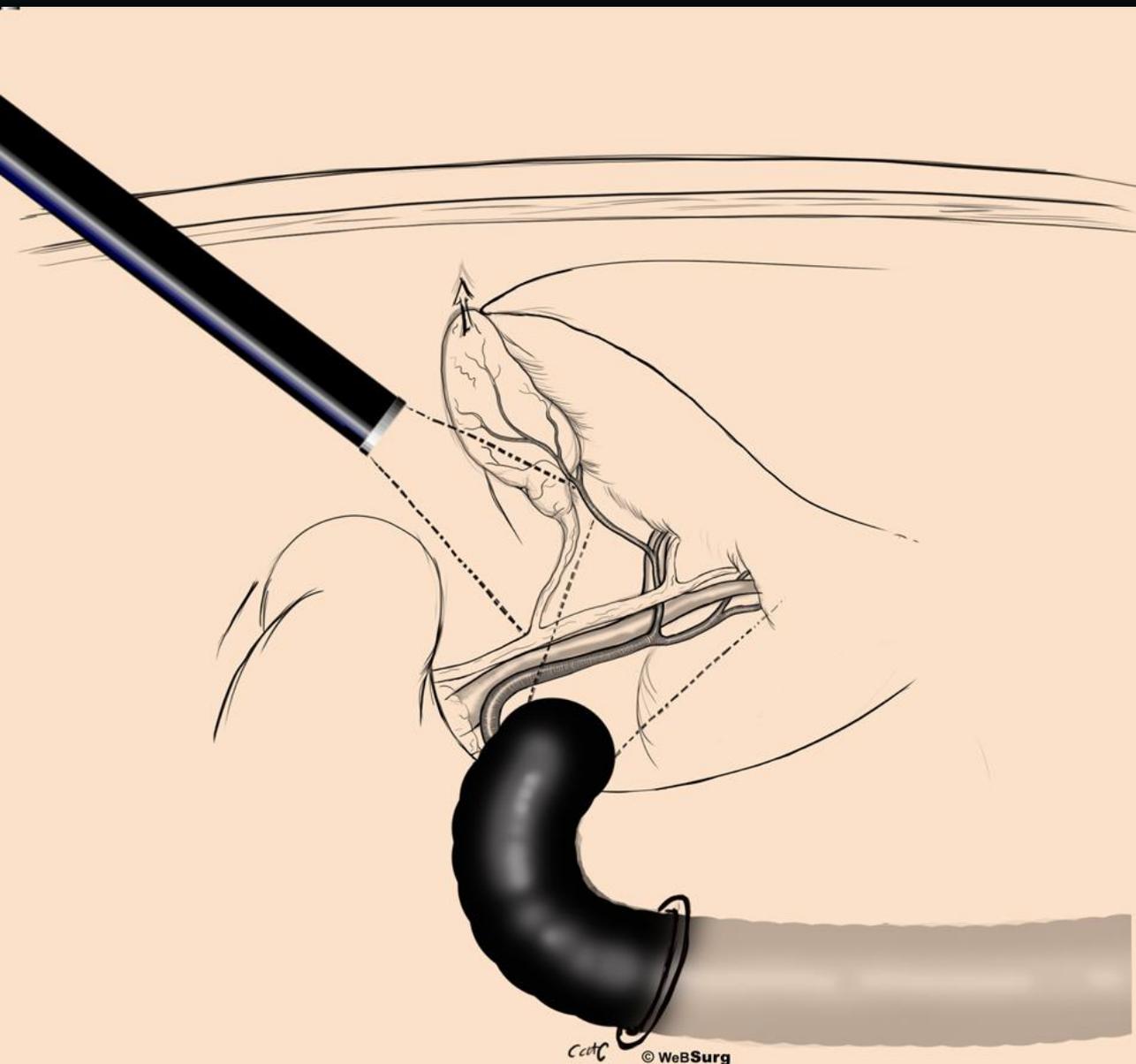

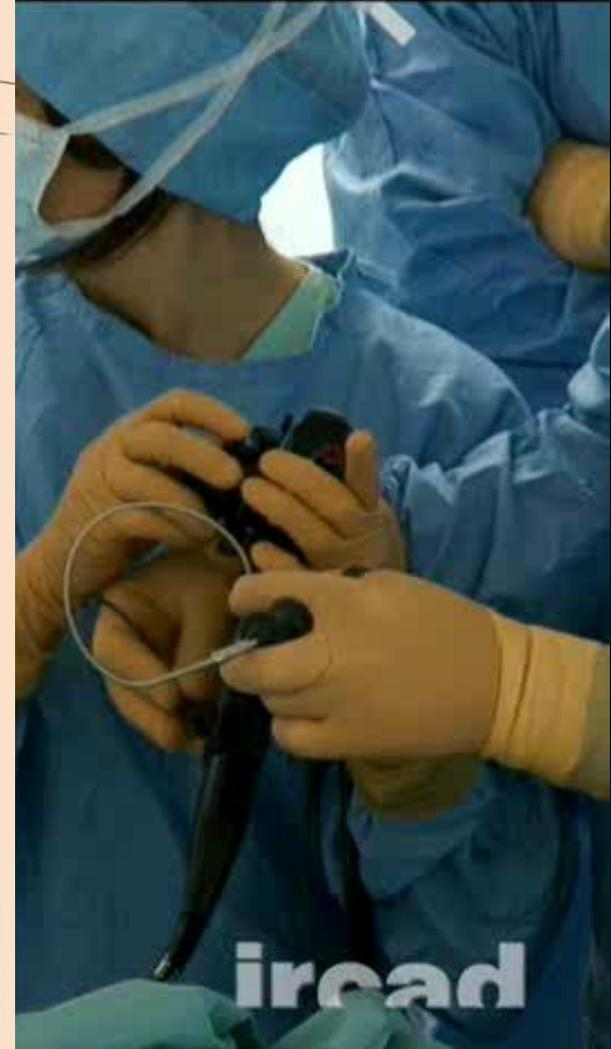

NOTES: Challenges

Optimal site for peritoneal access

Organ retraction

Triangulation

Tissue approximation

Problems

- Poor tools

- **scopes**

- Too flexible
 - Not fixed
 - small channels
 - parallel – close proximity : **!!! Triangulation !!!**

- **Instruments**

- Small
 - Poor grasp strength
 - No control at tip

- User interface

- Not ergonomic
 - Requires multiple assistants



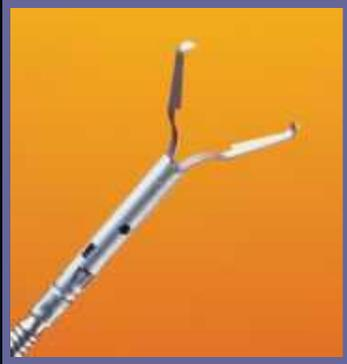

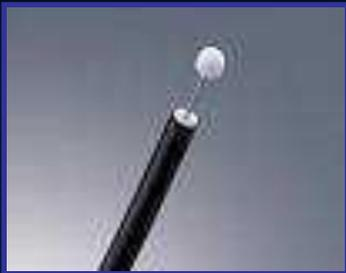

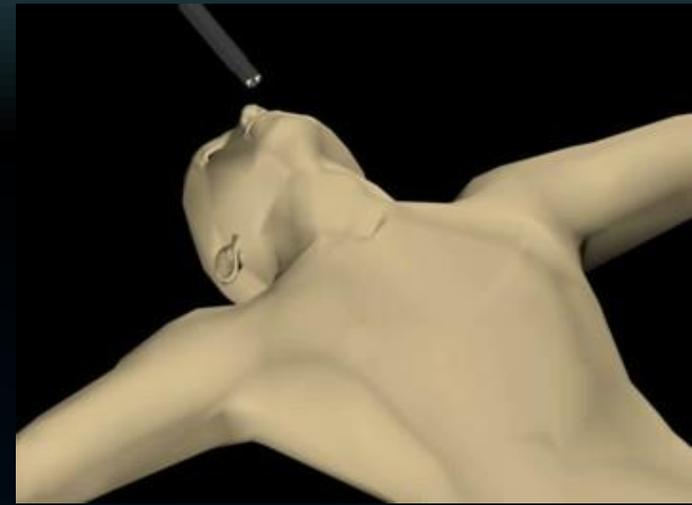

2005

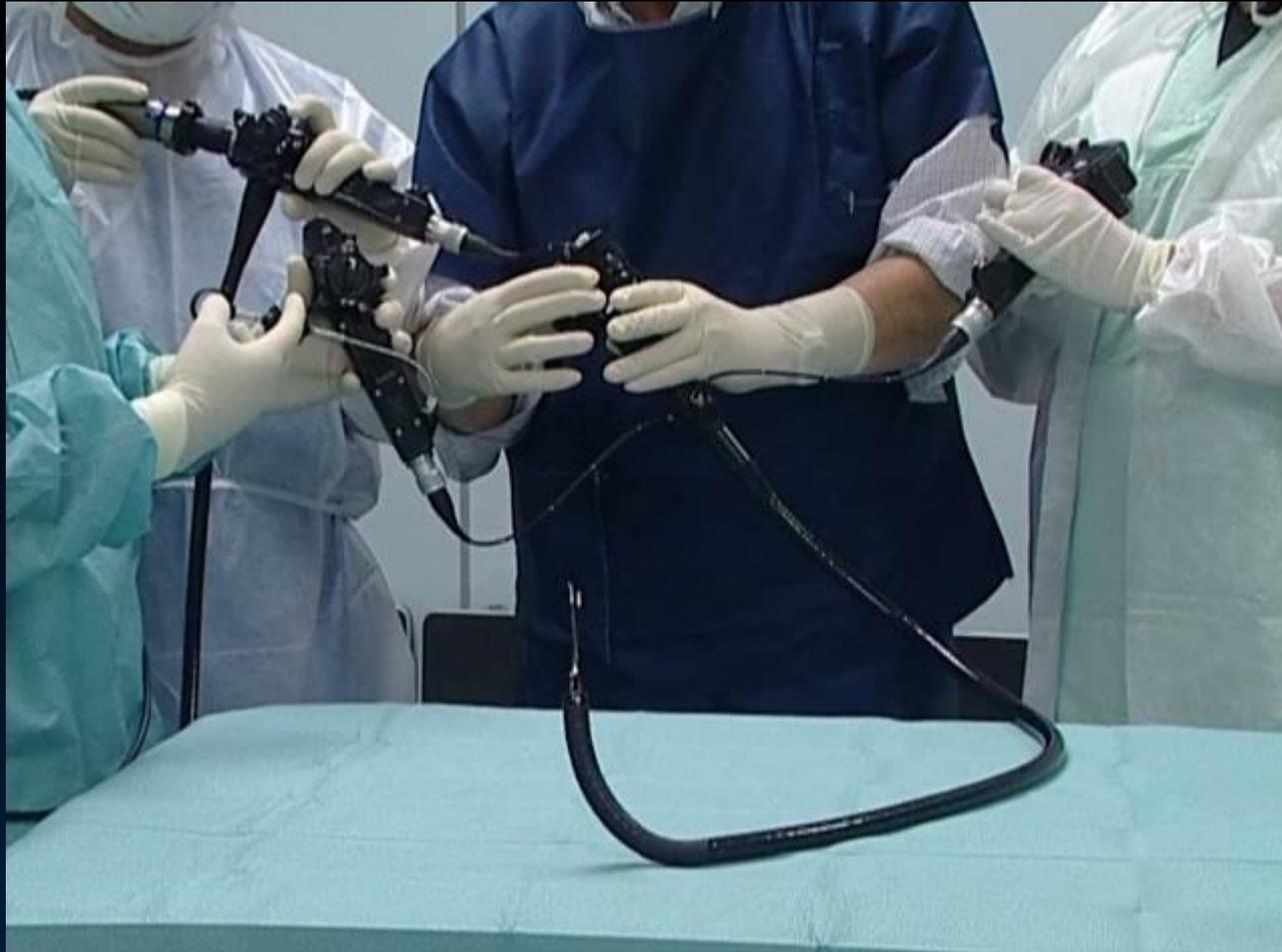

2005

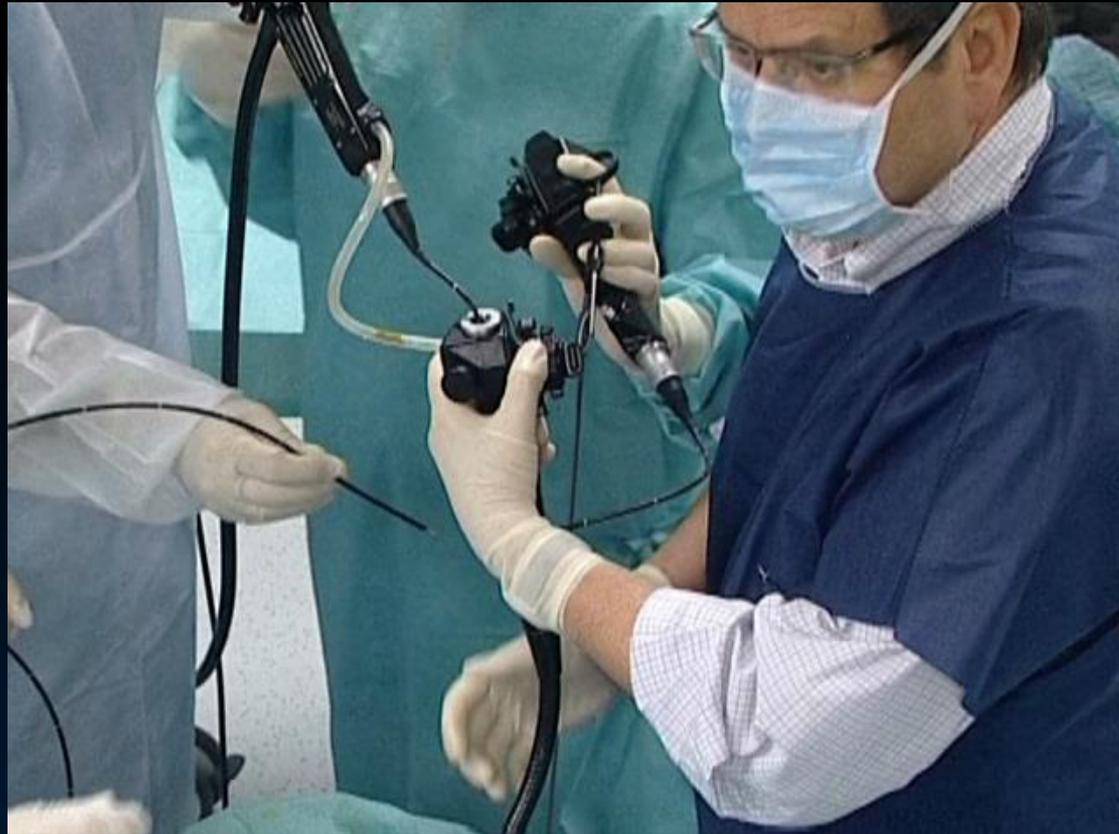

User FRIENDLY interface ?

2006

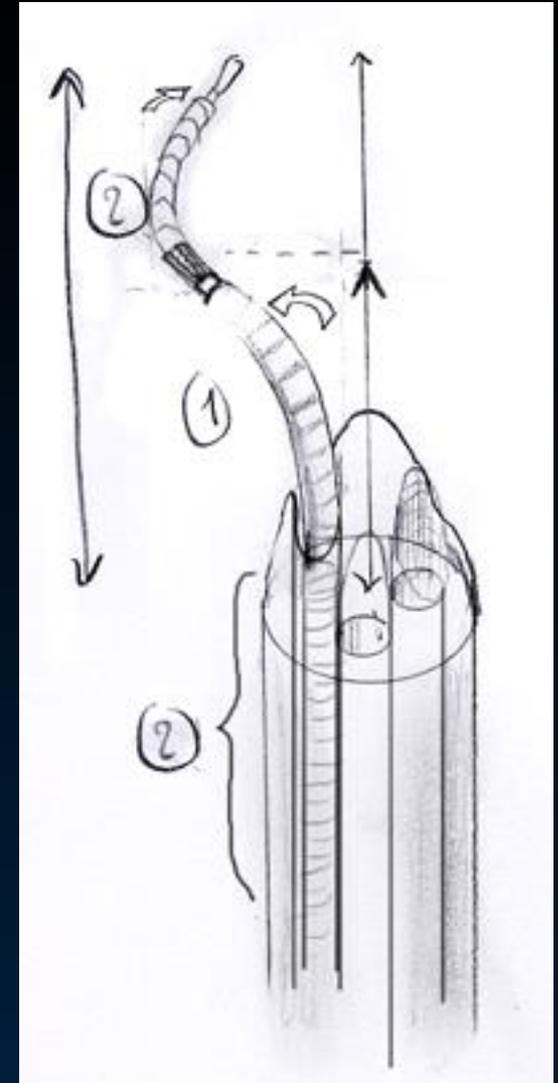

Anubiscope

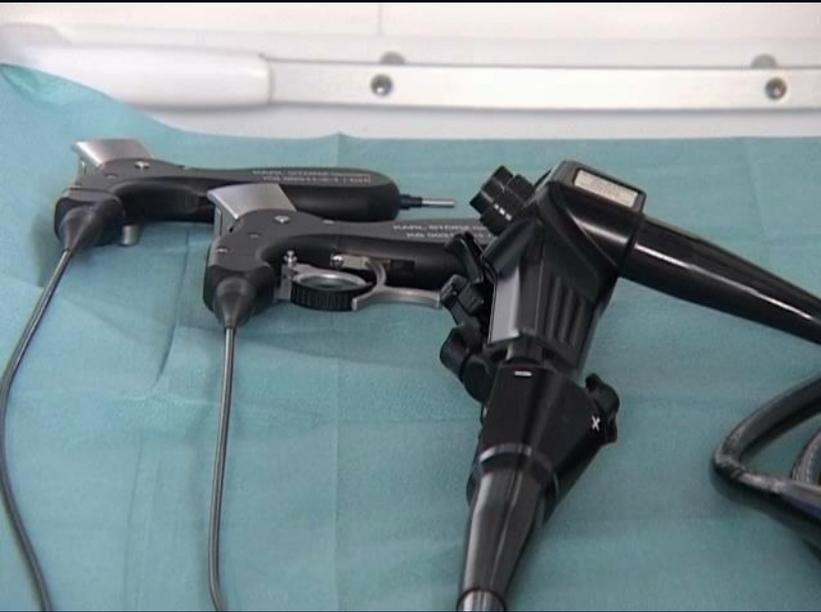

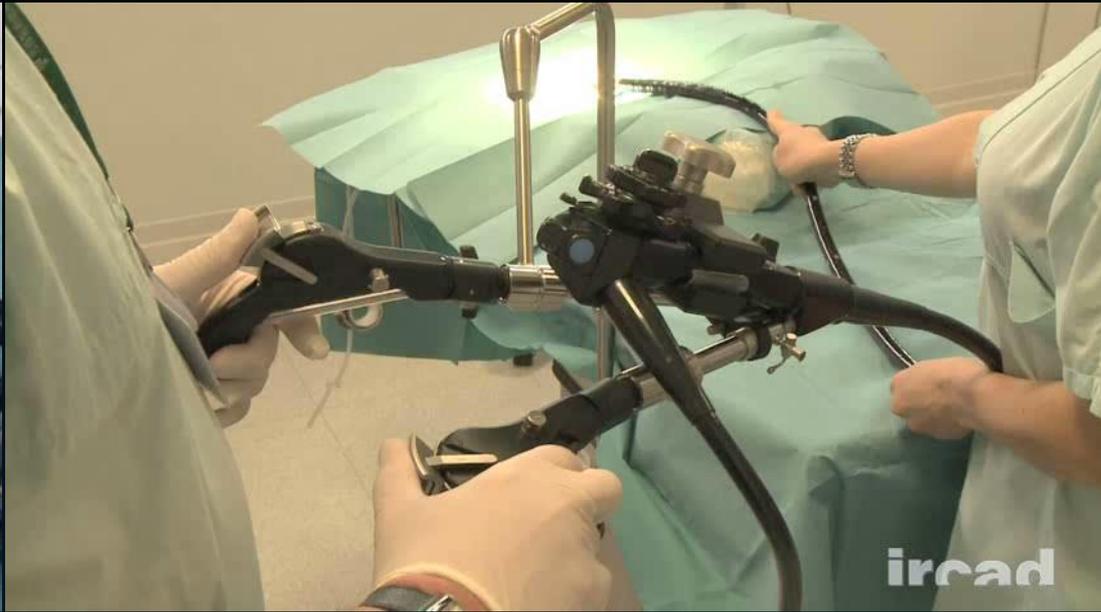

The surgical paradigm

Transgastric Access: anubiscope sutures

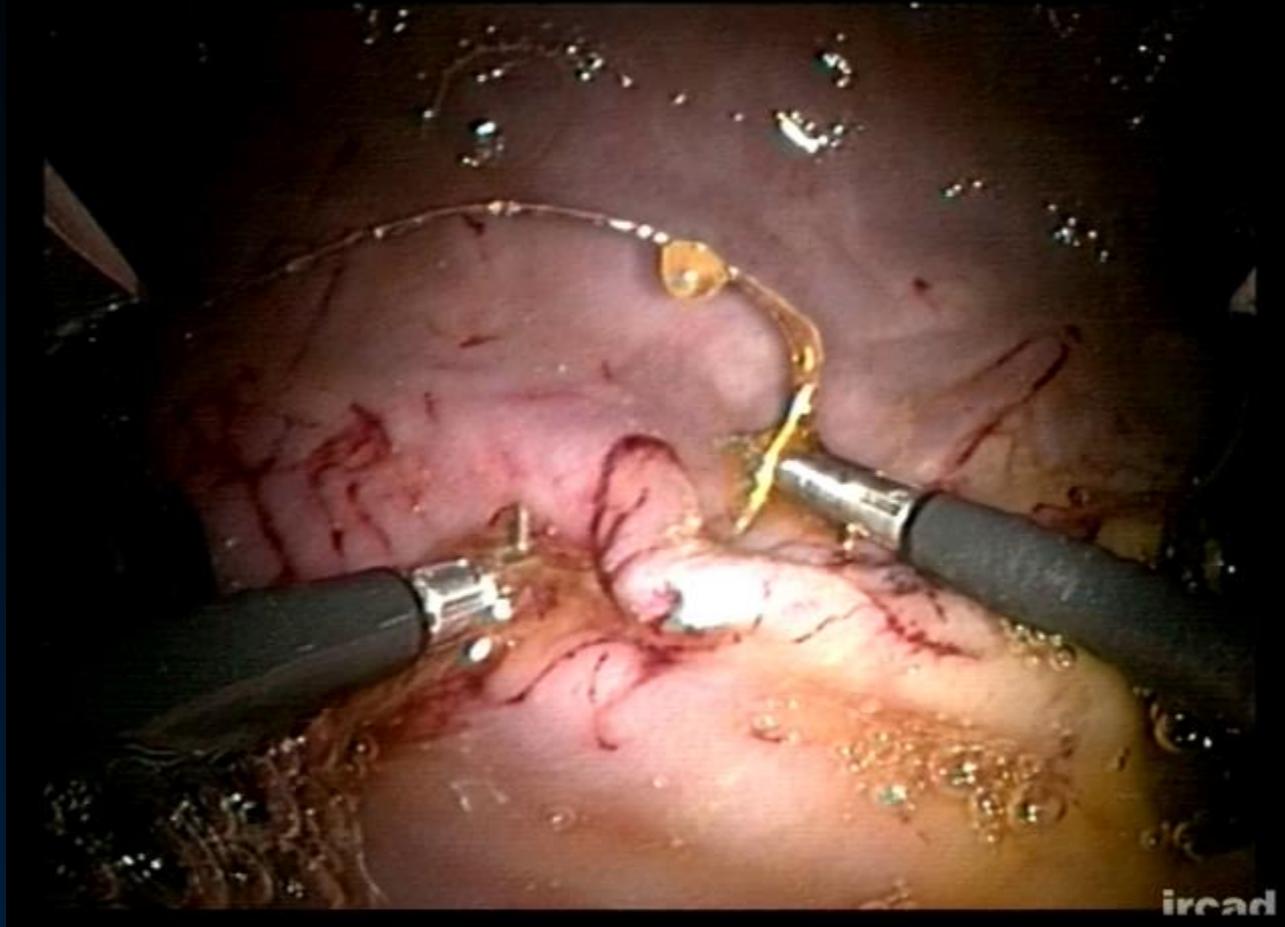

First Anubis TV cholecystectomy

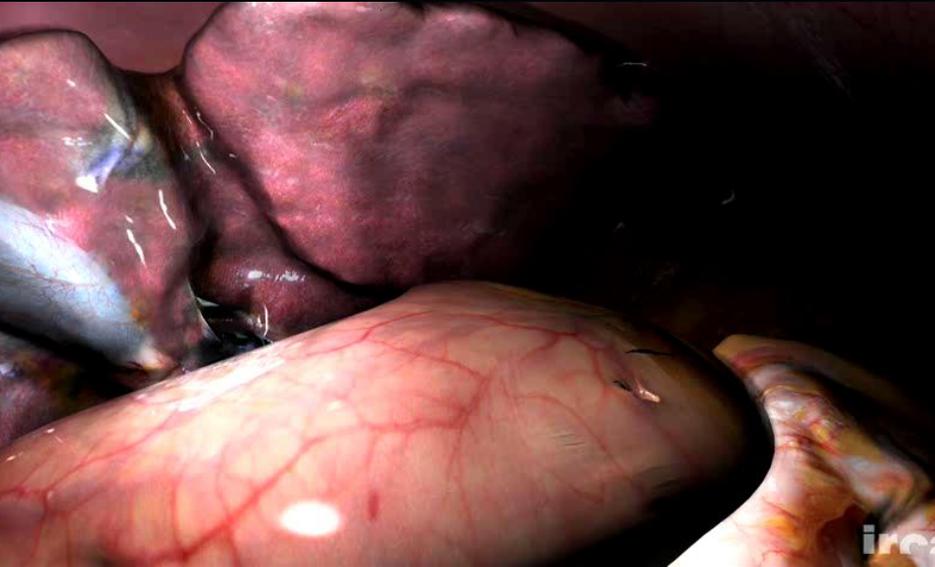

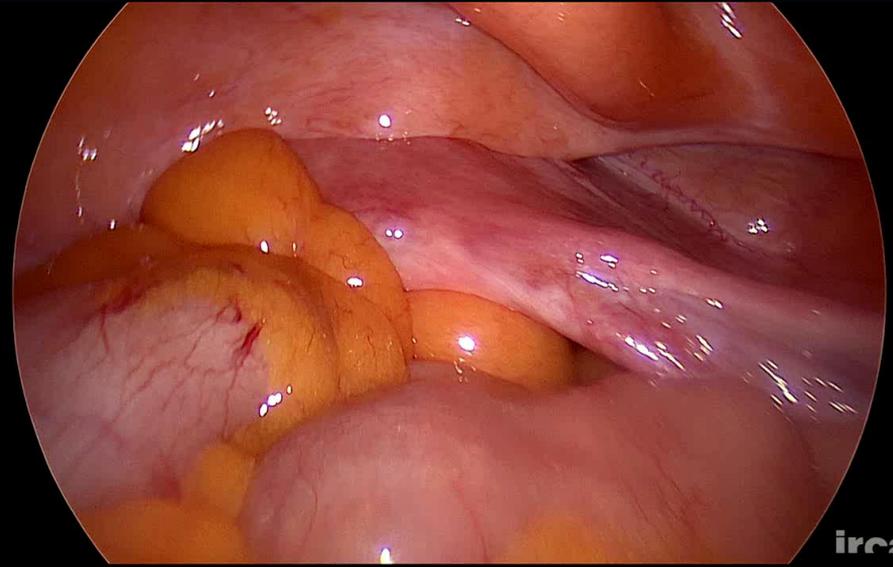

Flexible Robotic Platform – Telemanipulation of the Endoscope

Single user Master Slaves NOTES Robot



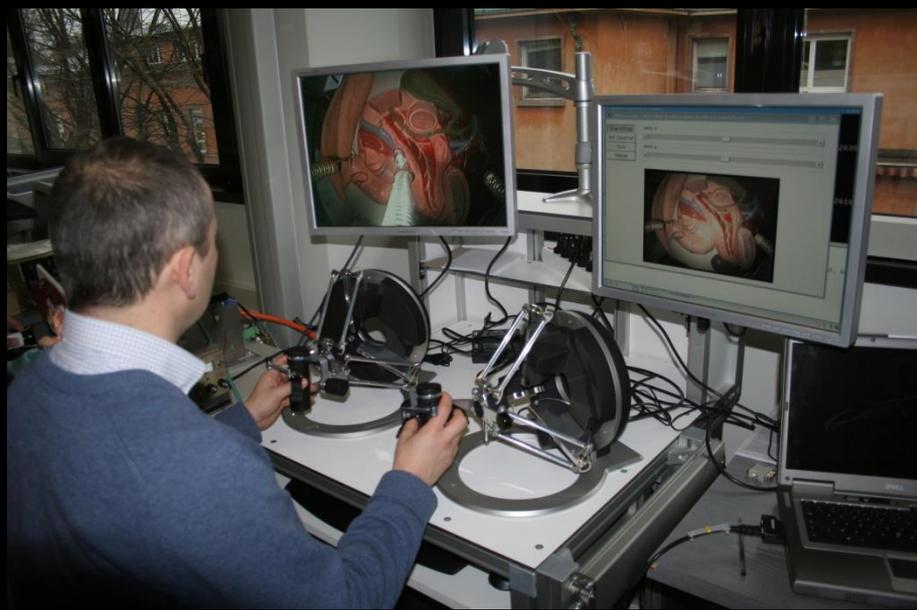

Flexible Robotic Platform – Telemanipulation of the Endoscope



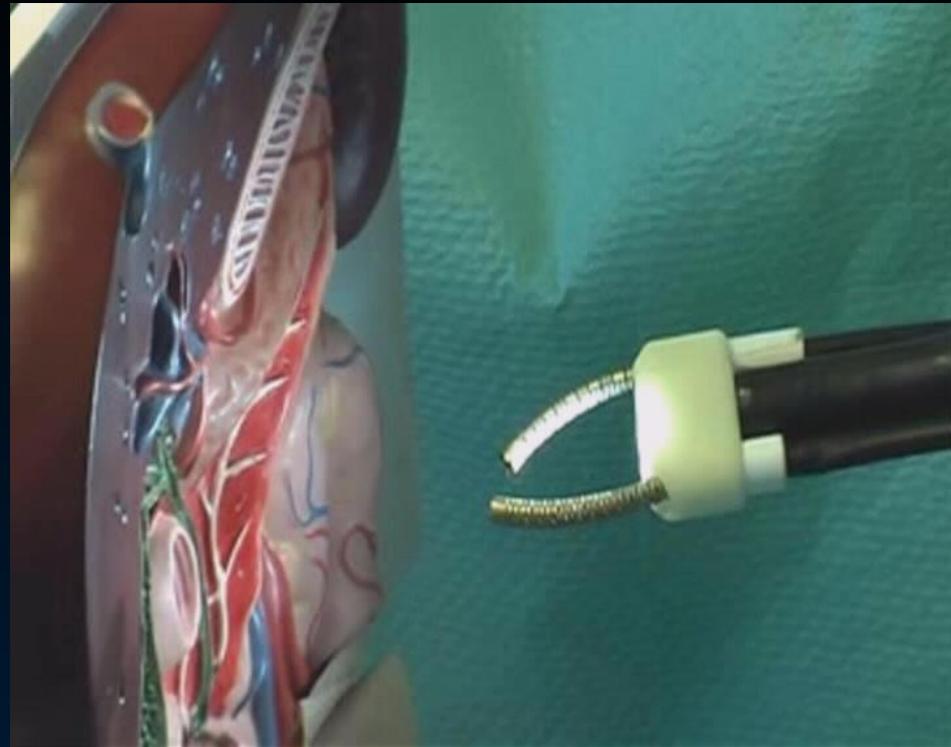

Simulation



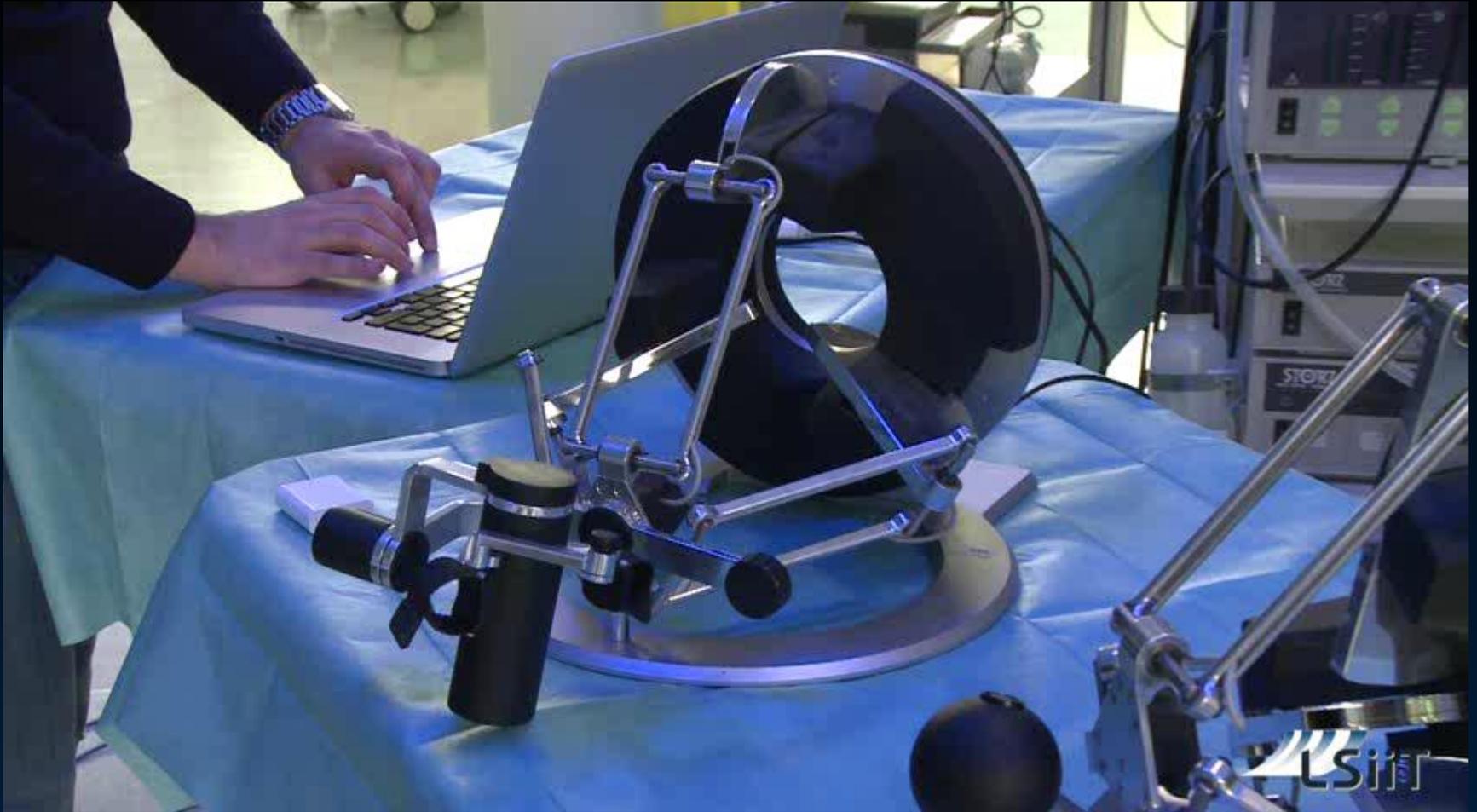

NO-SCAR

To

SCAR-LESS

SINGLE PORT: SCARLESS surgery

Rationale

- NOTES has technical and conceptual limitations
- Umbilicus is a natural scar of a natural orifice....
- Single incision: better **cosmetic** results
- **Pain** after laparoscopic surgery is related
to the number of trocars
- Less trocars, less **complications**



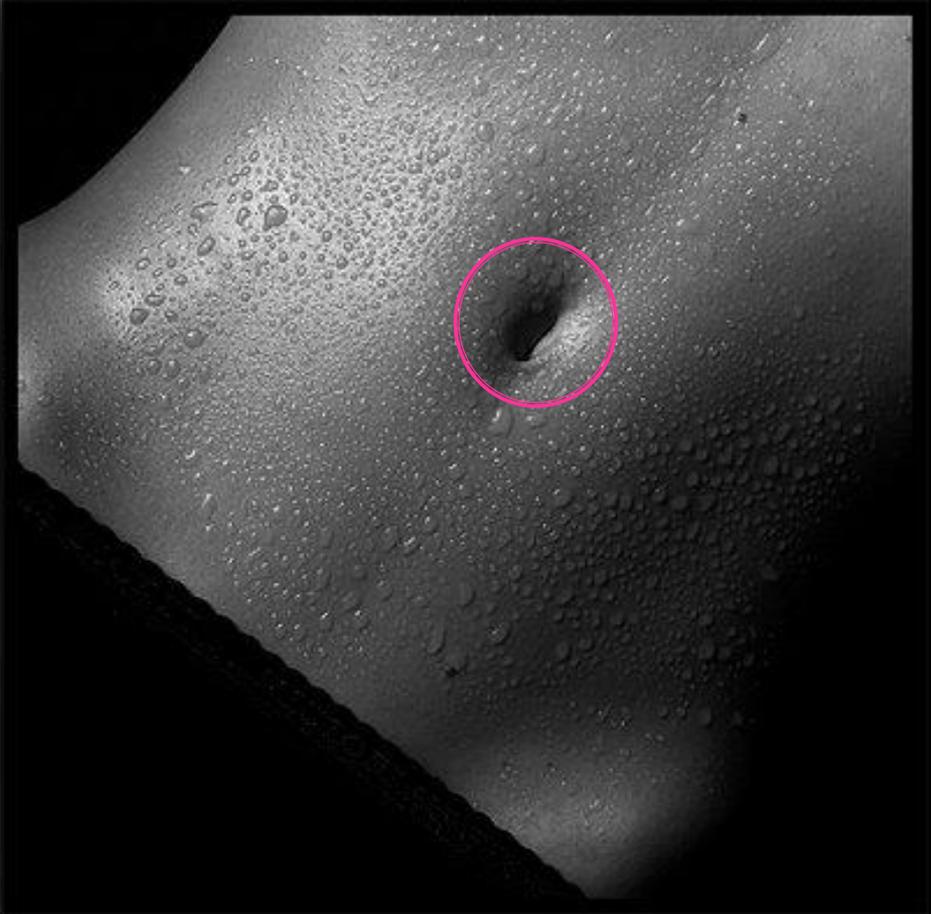

Single access laparoscopy

Single port	Single incision
<p>All instruments via one port</p> <ul style="list-style-type: none">➤ Trocars: rigid or flexible➤ Sleeves➤ All in one systems	<p>All instruments via a single skin incision- multiple fascia entry points</p> <p>Standard trocars</p>

NOTES-SINGLE PORT: Challenges

Optimal site for peritoneal access

Organ retraction

Triangulation

Tissue approximation

SINGLE PORT: Challenges

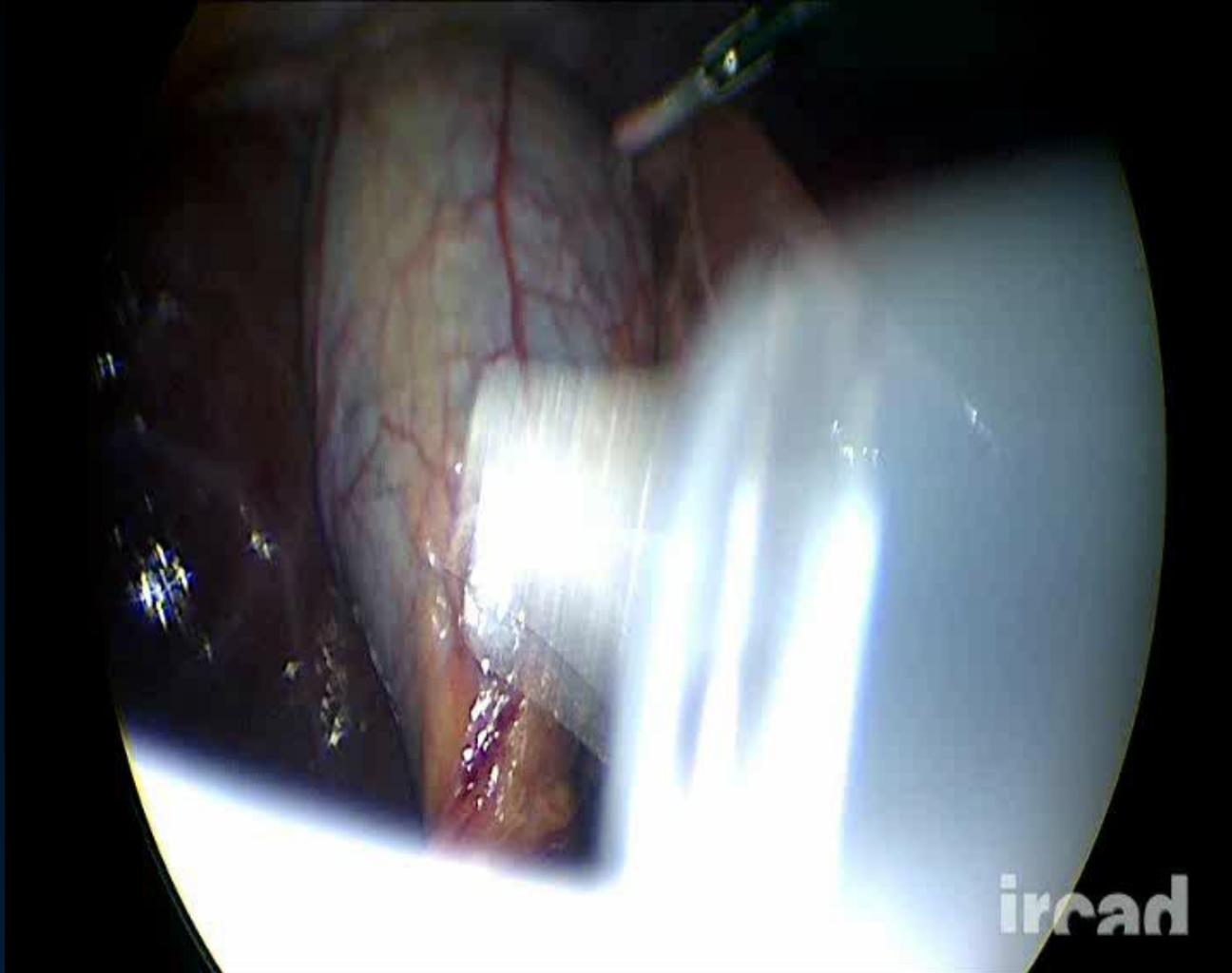

SINGLE PORT: Challenges

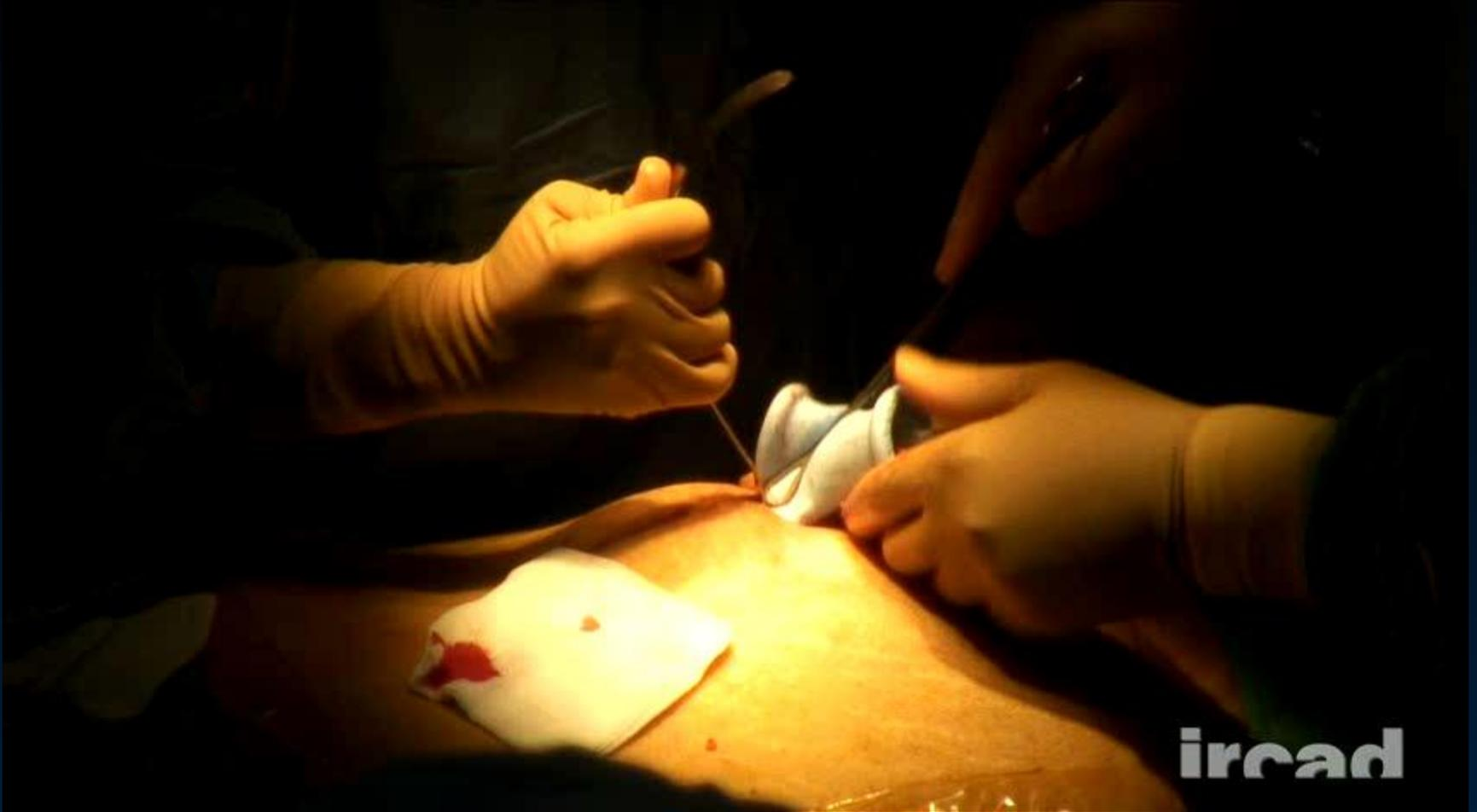

SINGLE PORT: Challenges

INSTRUMENTS



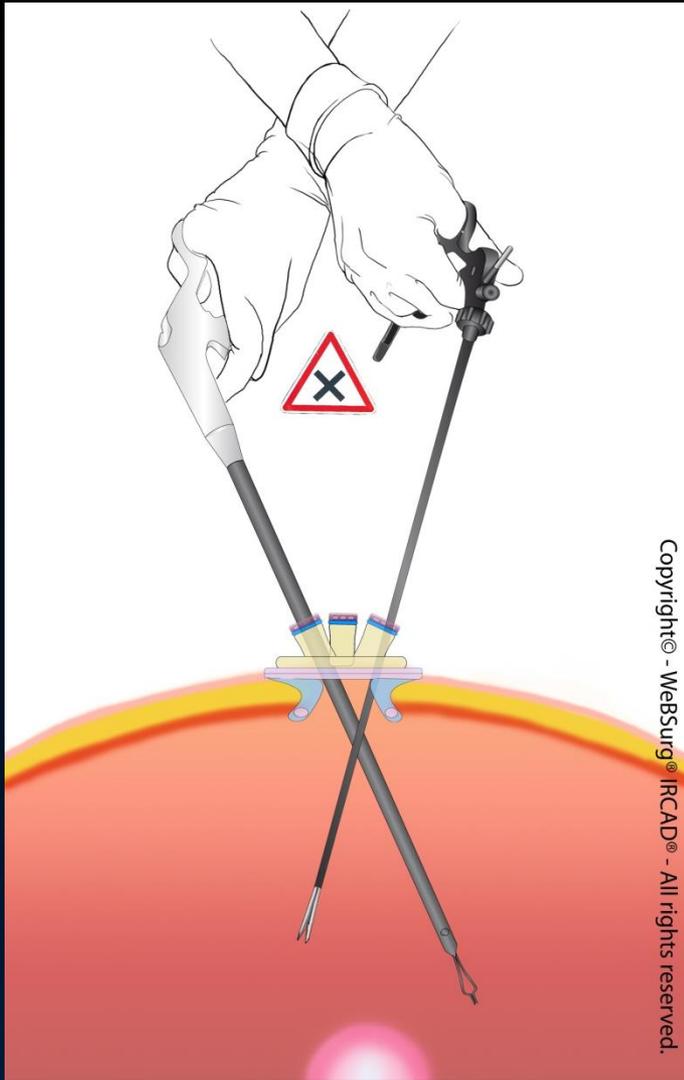

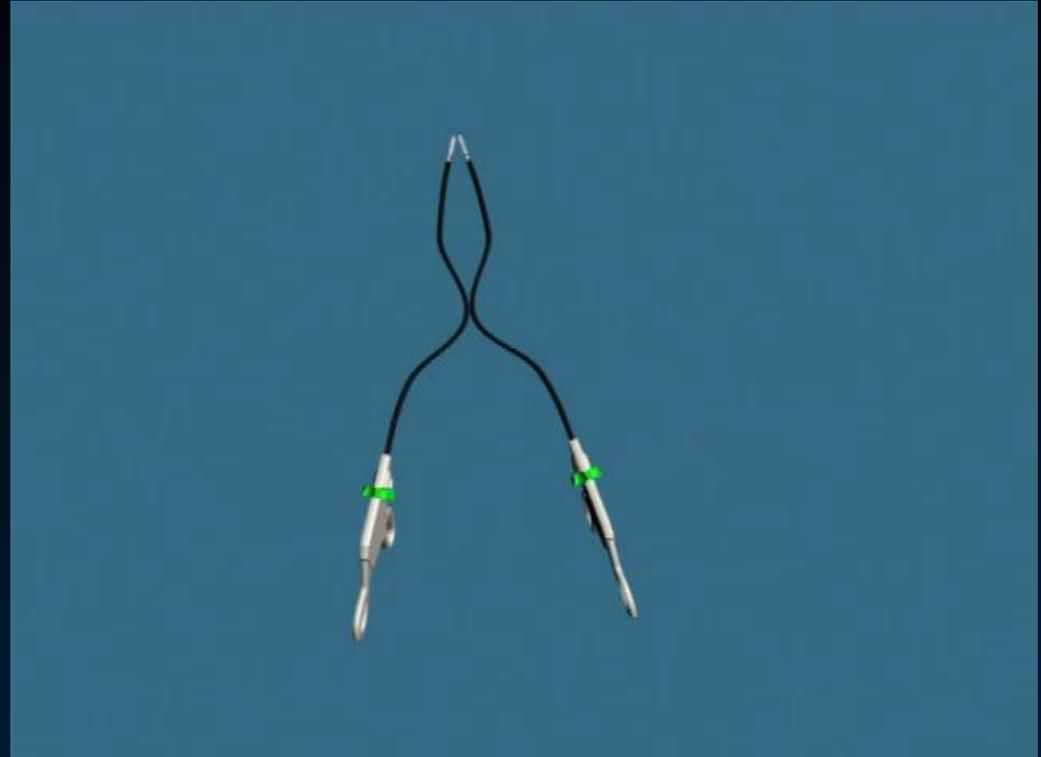

SINGLE PORT: Challenges



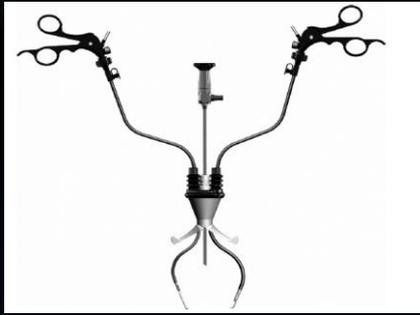

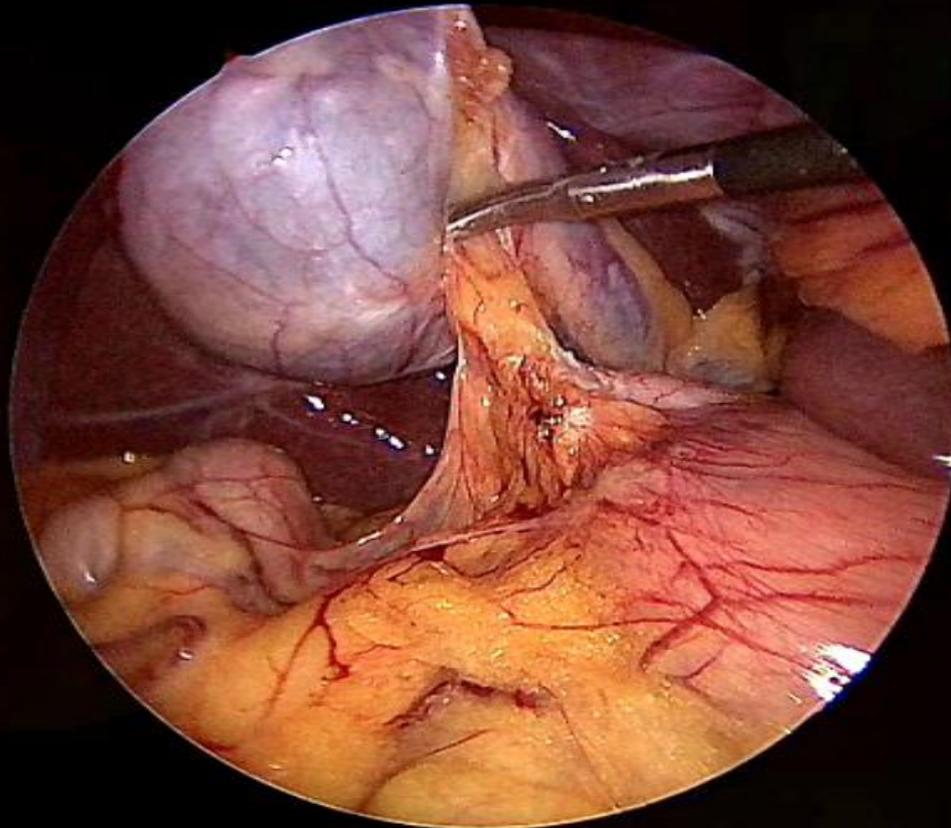

ircad

ircad

SINGLE PORT: Challenges



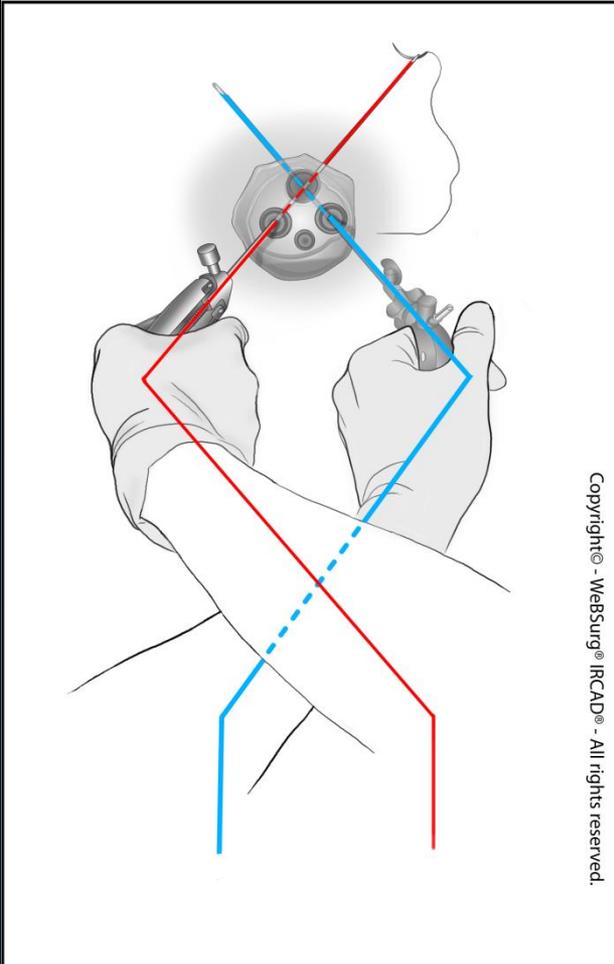

ROBOTIC

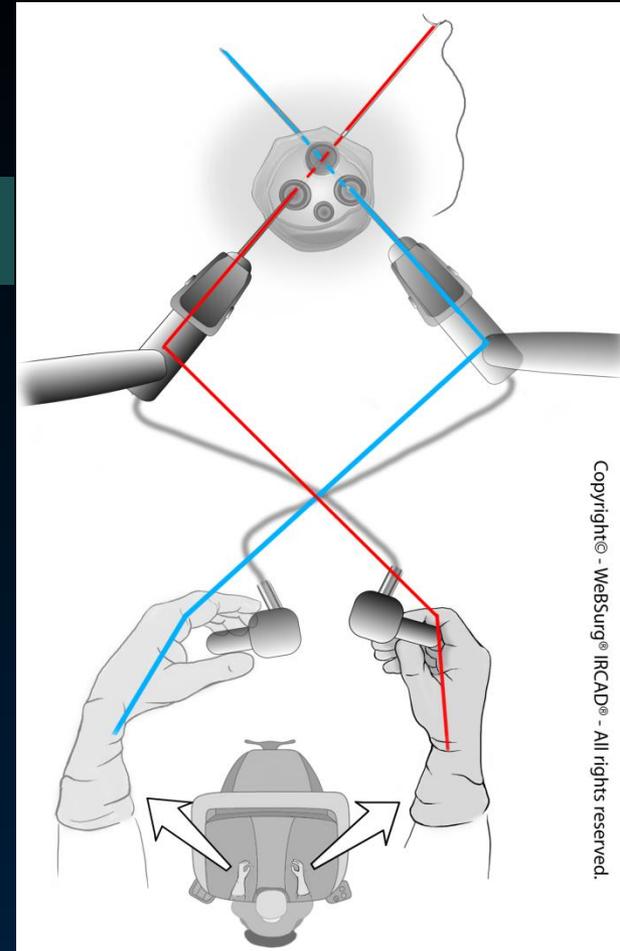

SINGLE PORT: Challenges



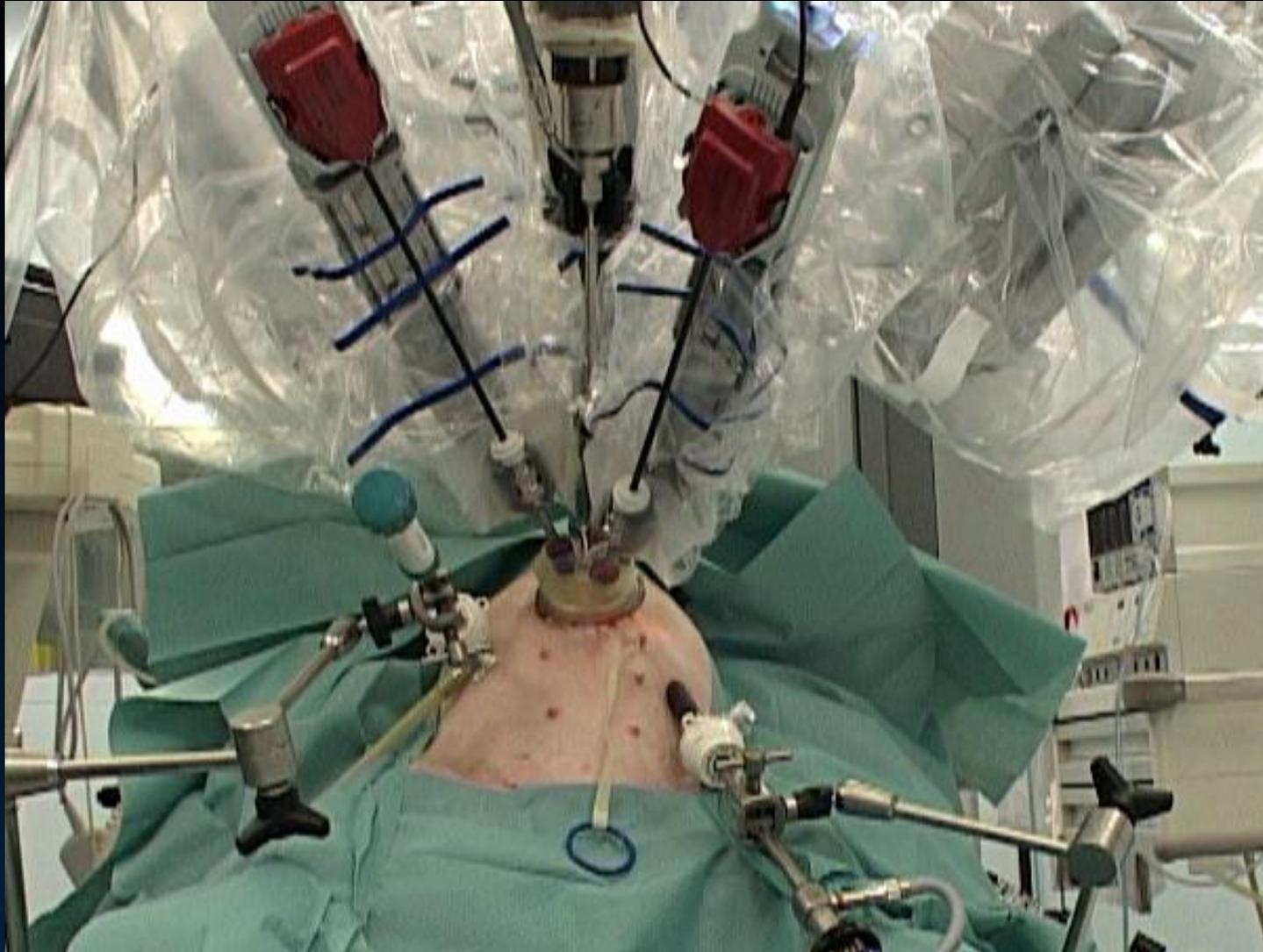

Fear

LESS



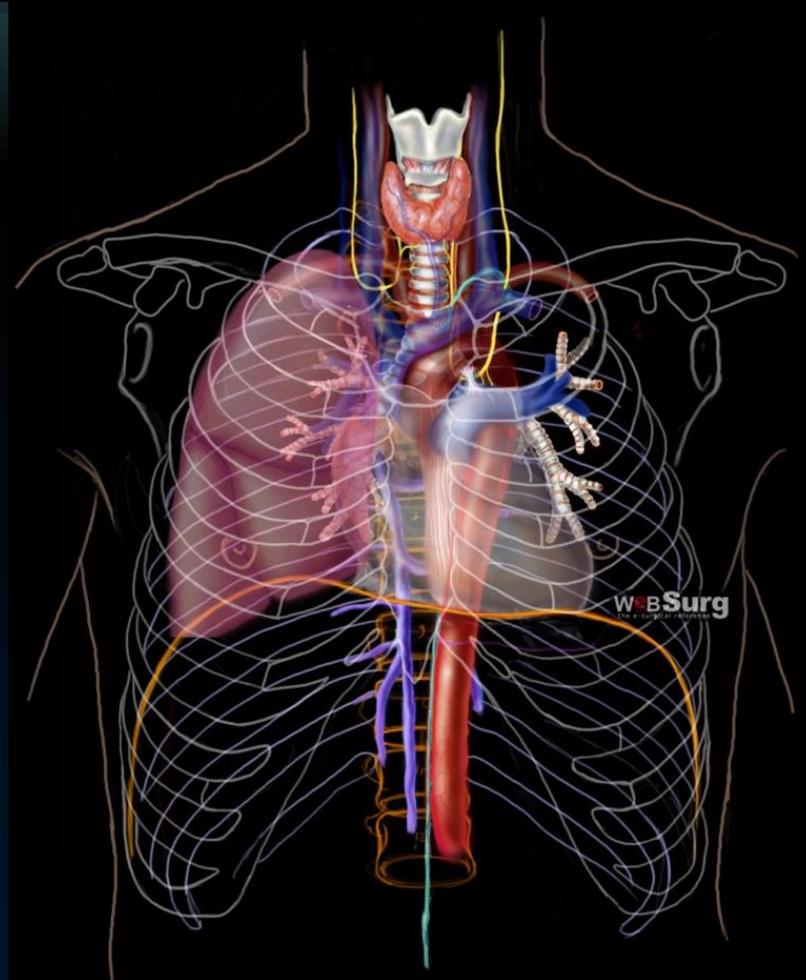

« God put the esophagus into the chest to hide it from surgeons.. »

Lee Swanstrom

Heller myotomy



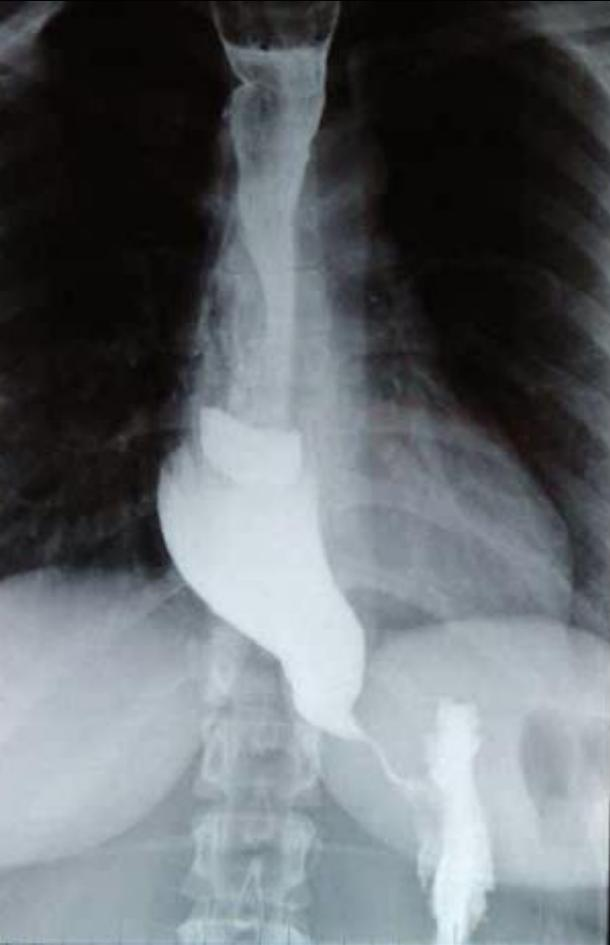

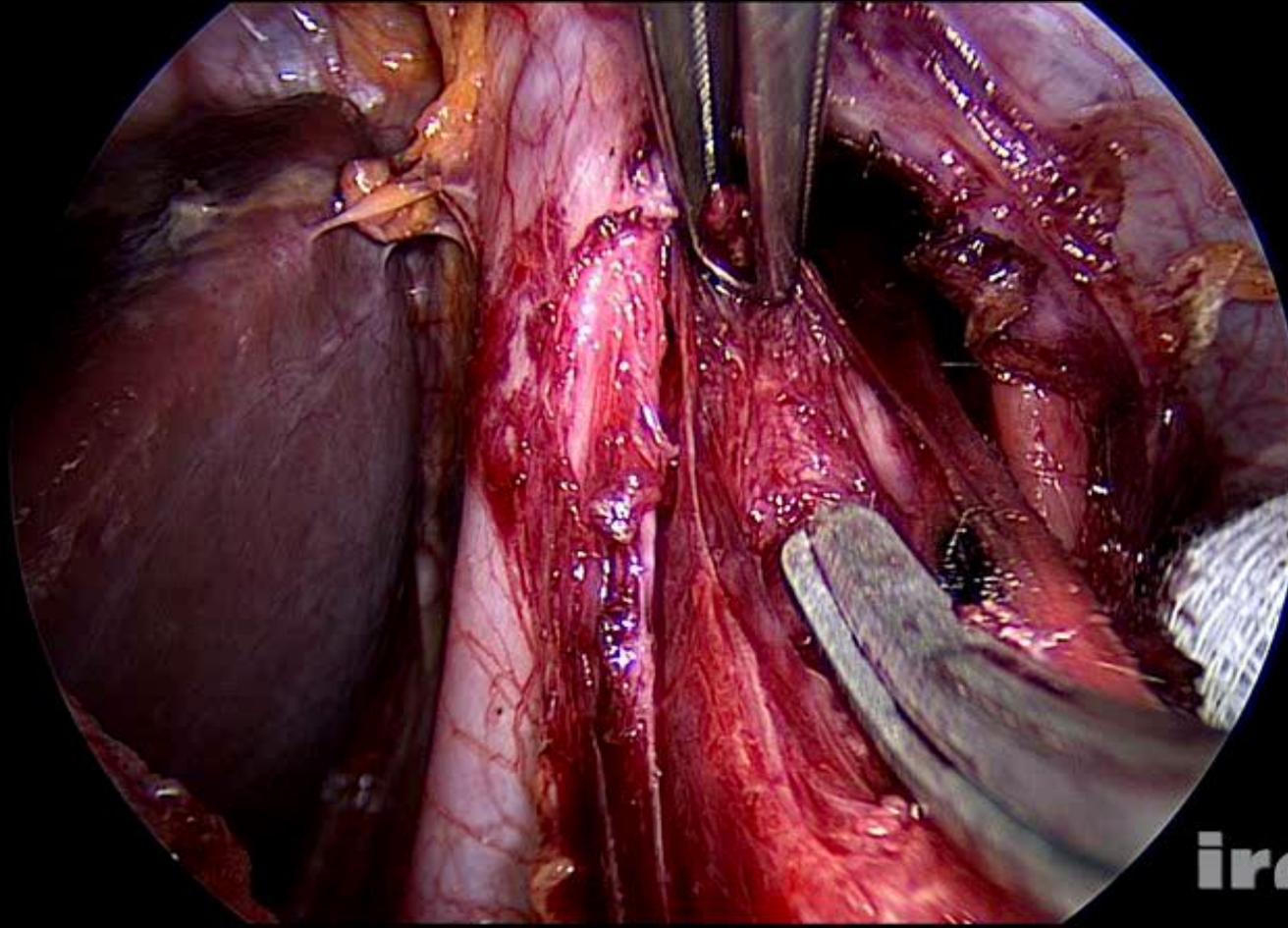

irc

H. Inoue

Per Oral Endoscopic Myotomy

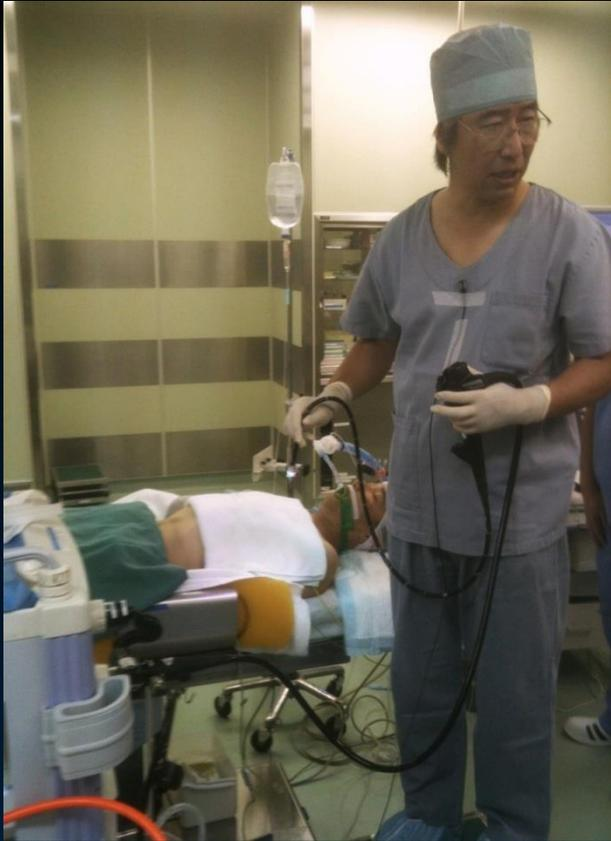

- DDW 2008
- 4 cases
- ESD technique

POEM



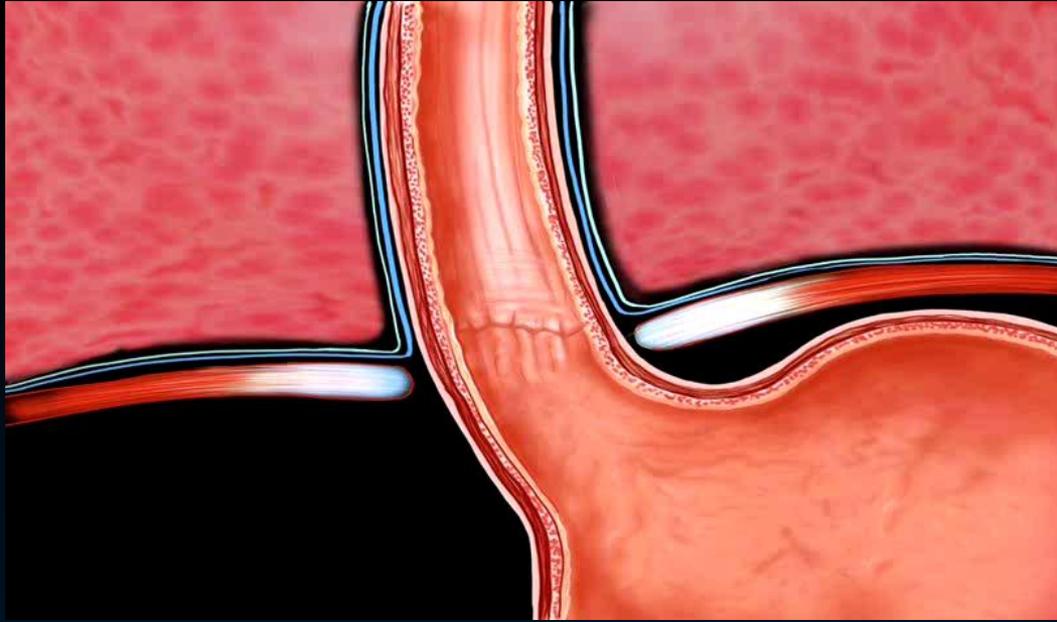

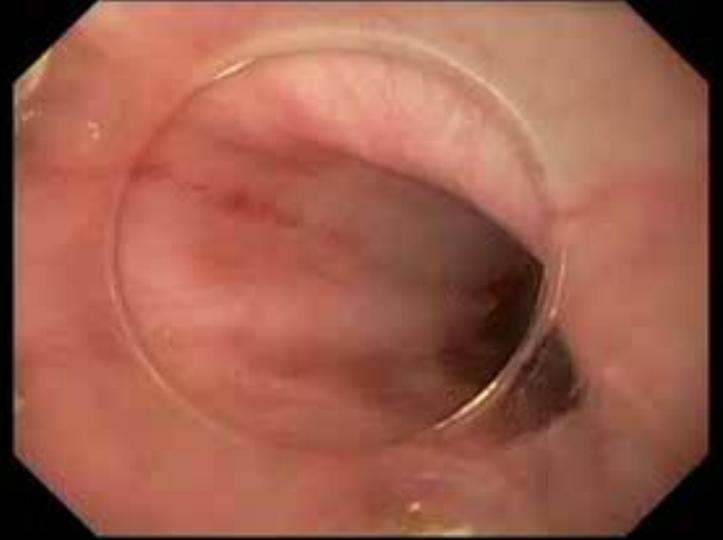

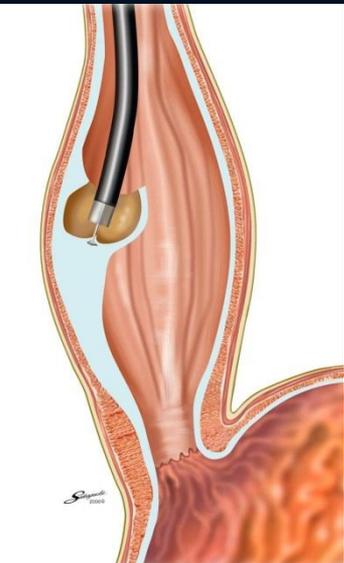

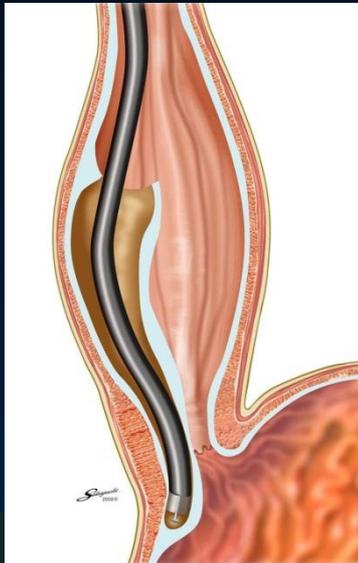

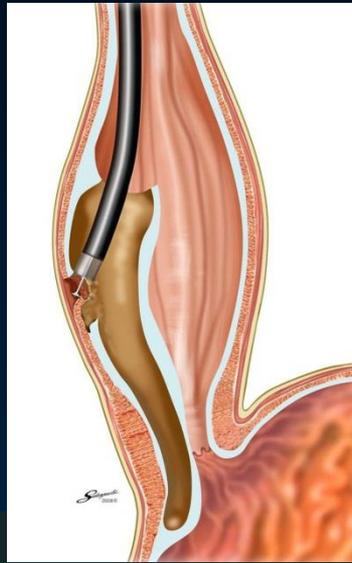

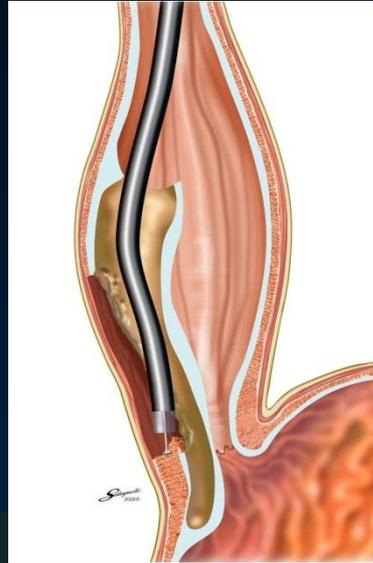

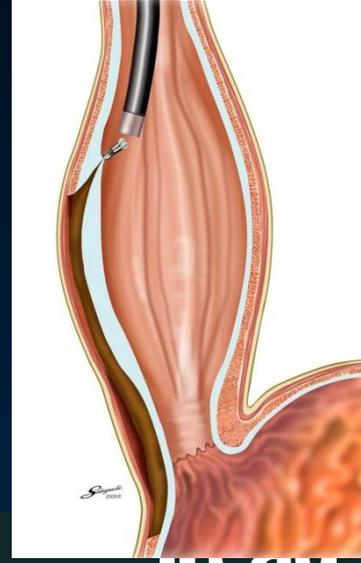

P.O.E.M



➤ **1500**
cases

Conclusions

Evolution de la Chirurgie et de l'Endoscopie

INVASIVENESS

surgery

Laparoscopic surgery

NOTES ?

1900

1950

1980

2004

TIMELINE

ircad



Evolution de la Chirurgie et de l'Endoscopie

INVASIVENESS



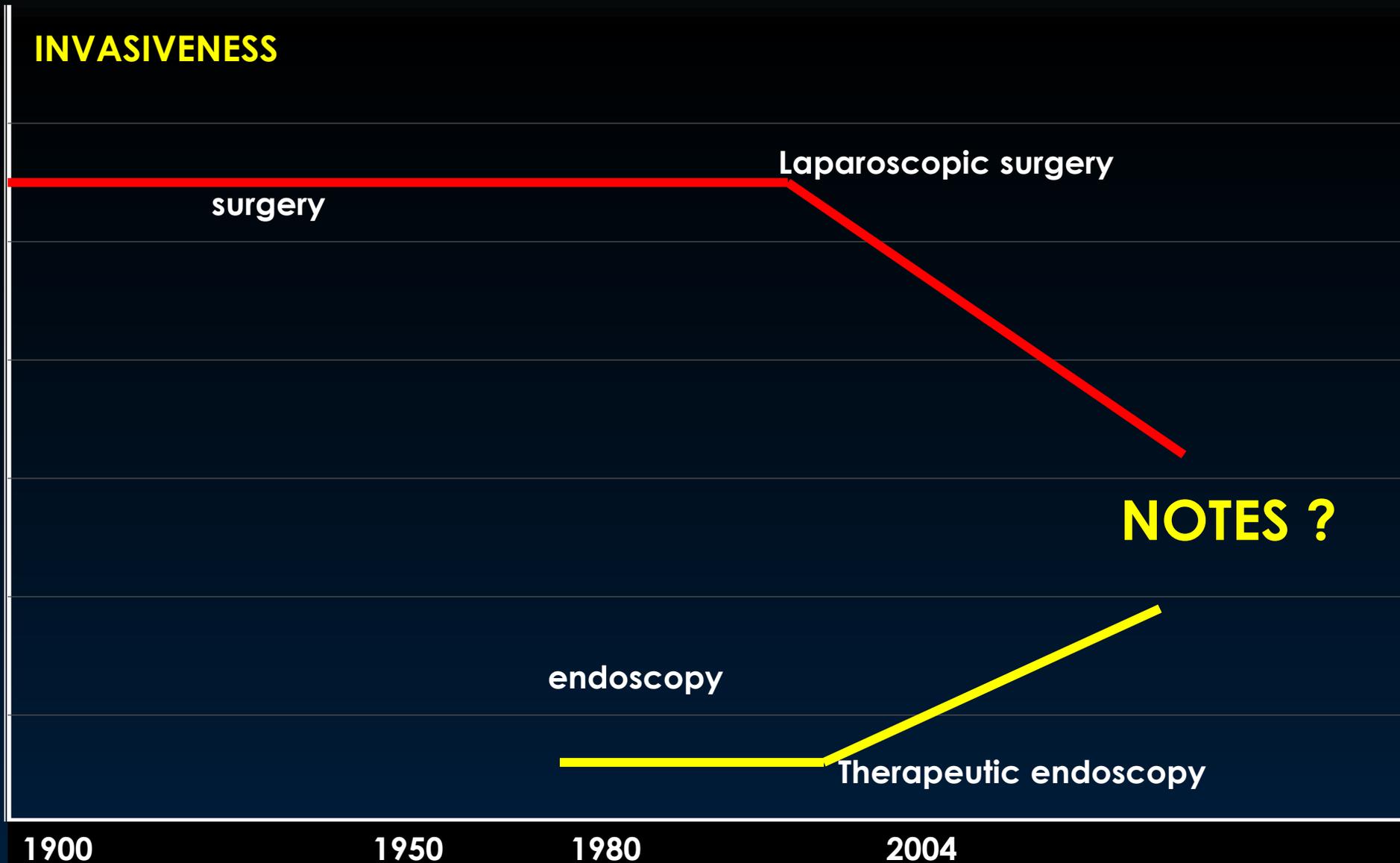

NOTES ?

1900

1950

1980

2004

TIMELINE

ircad

The "HYPE FACTOR"



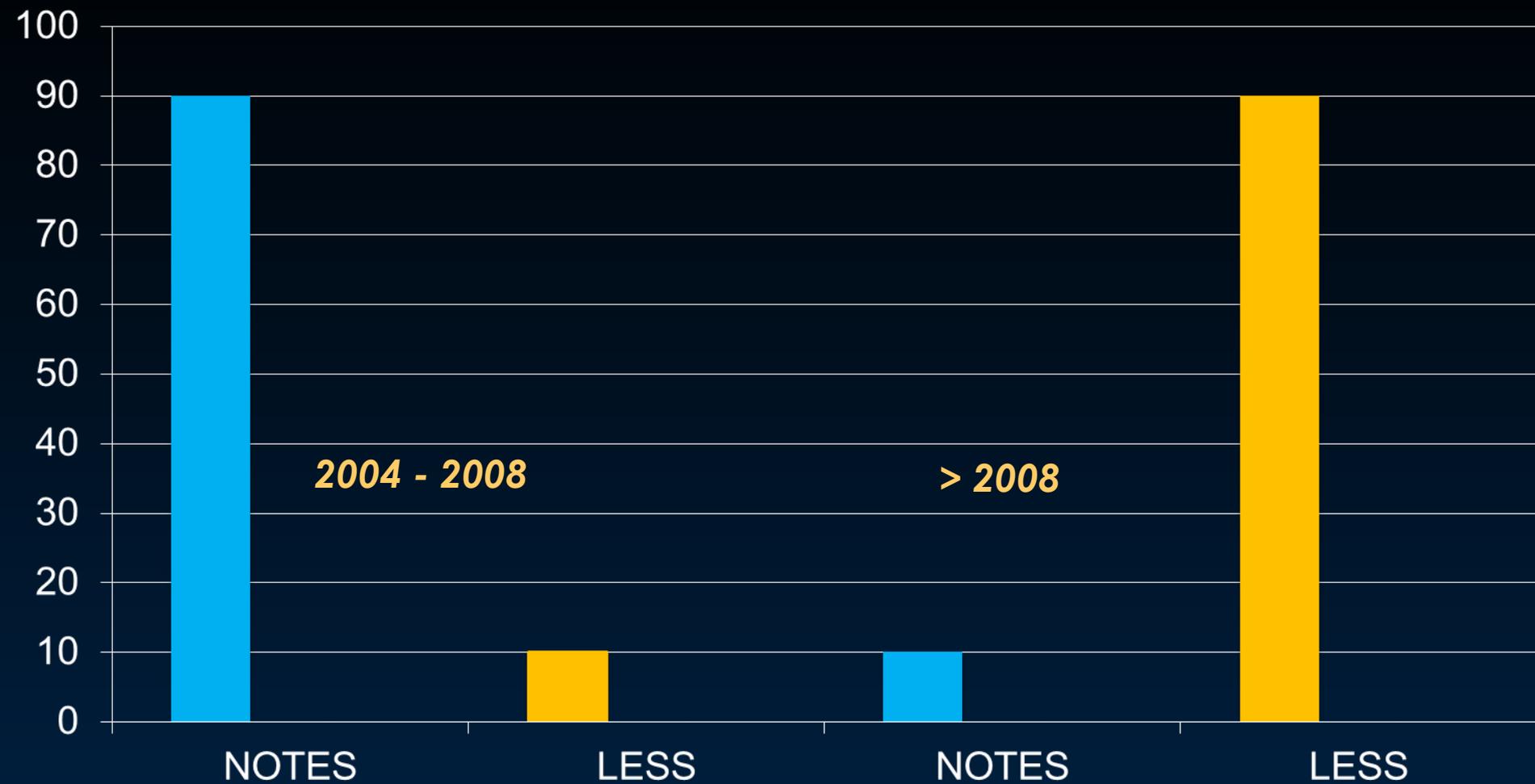

NOTES Current Human Applications

Conclusions

1. Totally NOTES cholecystectomy - appendectomy are feasible
2. Major limitation
instrumentation – clips (patient safety) – retraction
potential for R&D
3. Current techniques : Hybrid NOTES (trocar)
4. No clinical conclusions at this point
5. Other applications under evaluation:
POEM has shown good results with low morbidity

NOTES ENDOLUMENAL

- ✓ ESD
- ✓ POEM
- ✓ GERD
- ✓ ENDOBARIATRICS
 - Bariatric revision
 - Primary procedure

Surgeries Replaced By Endoscopic Procedures

- ✓ GERD
- ✓ Biliary tract disease
- ✓ Panc. Pseudocysts
- ✓ PUD
- ✓ Varices
- ✓ Hemorrhoids
- ✓ Achalasia
- ✓ Barrett's esophagus
- ✓ Intestinal neoplasms
 - Esophagus
 - Stomach
 - Rectum
- ✓ Fistula
- ✓ Strictures
- ✓ Enteral access
- ✓ Incontinence

Surgeries Replaced By Endoscopic Procedures

✓ cancer

- oesophagus
- stomach
- Rectum

% of cancer treated by ESD
(endoscopic submucosal dissection)

2017-80%...?.

2012- 50%

2009- 40%



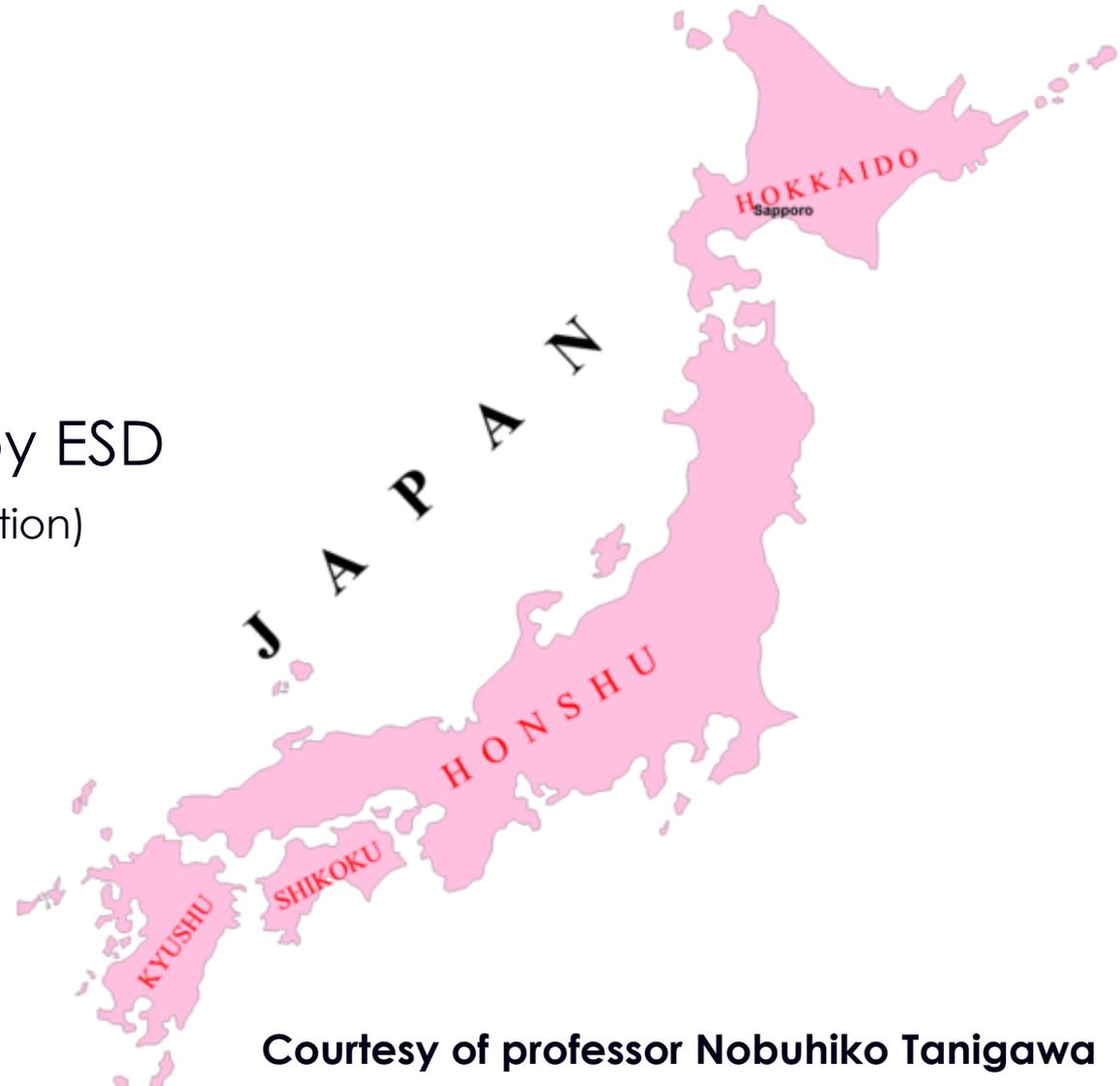

Courtesy of professor Nobuhiko Tanigawa

Learn and teach flexible endoscopy



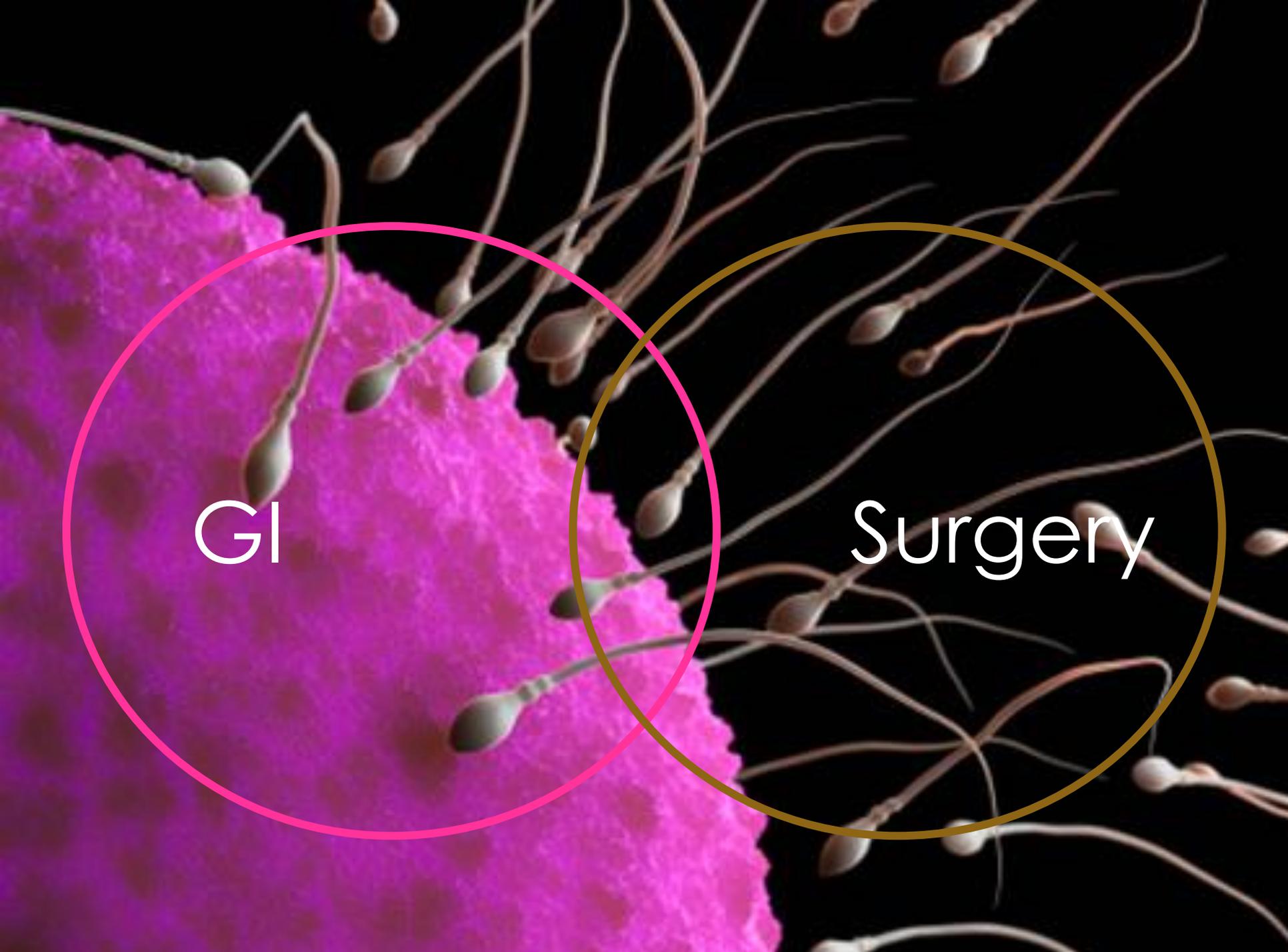

The image shows a microscopic view of a biological structure. On the left, there is a large, porous, pinkish-purple mass. From this mass, numerous thin, light-colored filaments extend outwards. At the end of each filament is a small, green, teardrop-shaped structure. Two overlapping circles are drawn over the image: a pink circle on the left and a yellow circle on the right. The text 'GI' is centered within the pink circle, and the text 'Surgery' is centered within the yellow circle.

GI

Surgery

ESD with a surgical paradigm

The Anubiscope

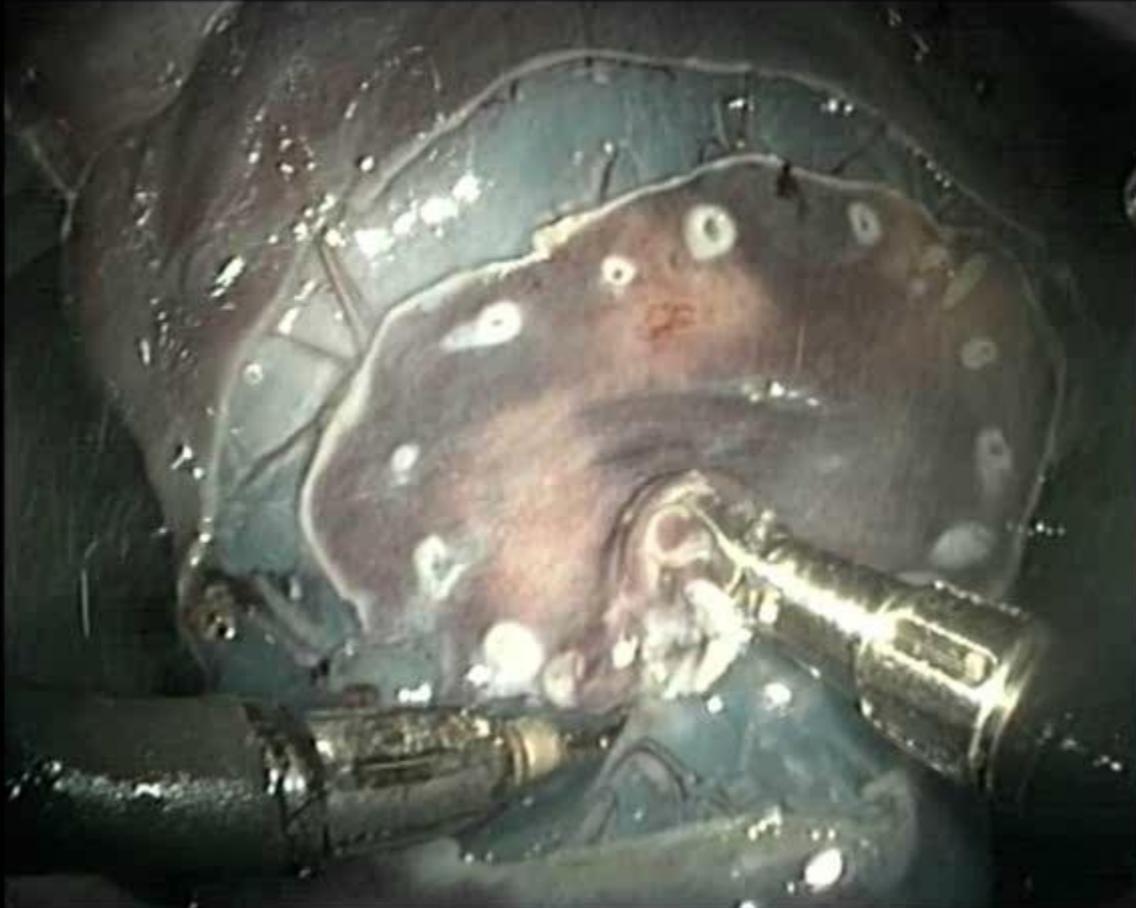

ircad

ircad

Transoral Endoscopic Inner Layer Esophagectomy

Courtesy B.A. Jobe

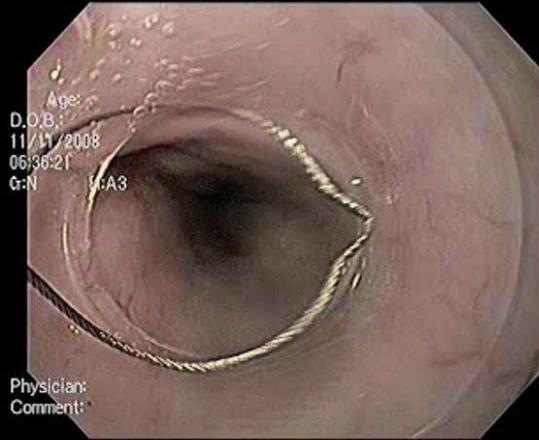

Age:
D.O.B.:
11/04/2008
12:22:43
Gr:N In:A3

Physician:
Comment:



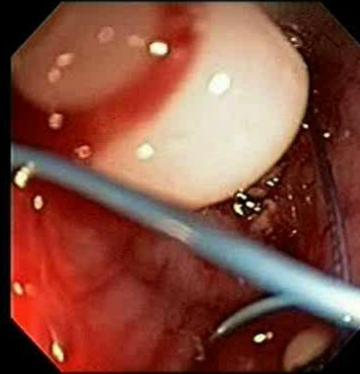

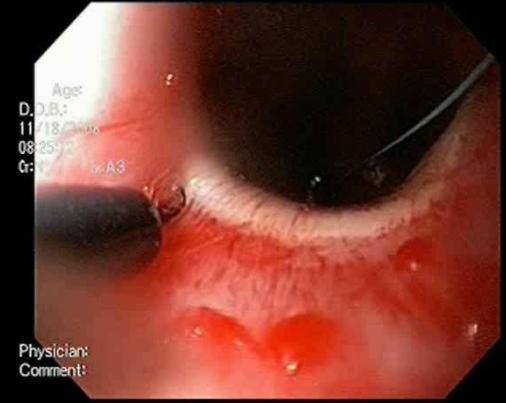

MRI sentinel node mapping – Ann NY Acad Sci 2011



IHU Strasbourg programme de recherche

Databank : Digital & Biological Material

**Pre-operative
Medical Imaging**

**Digital Patient
Modelling**

**Surgical Planning
& Simulation**

**Intra-operative
Medical Imaging**



**Education
& Network**

**Biological
Targetting**

**Robotics &
Automation**

**New Surgical
Devices**

**Tracking &
Augmented reality**

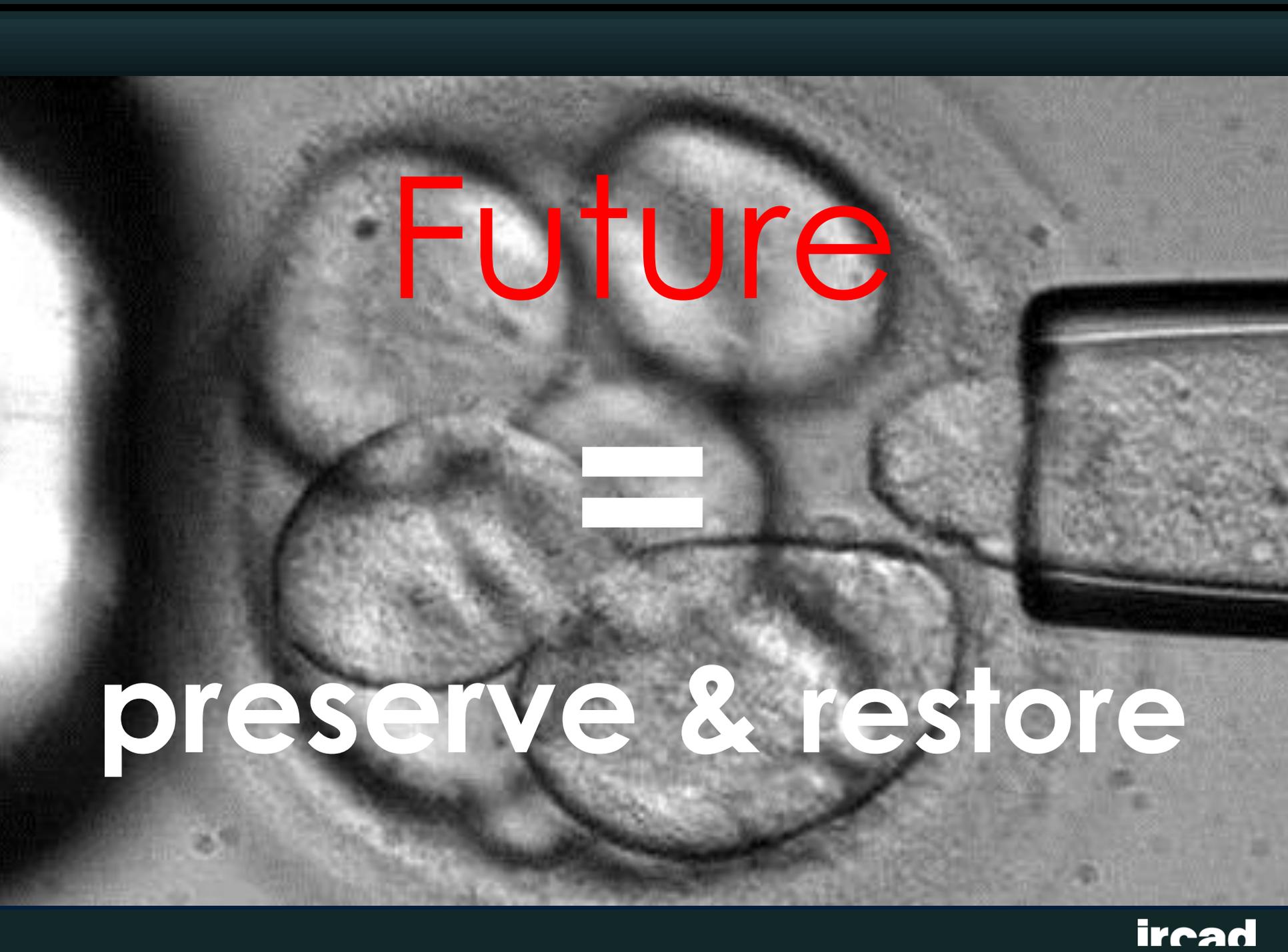

A grayscale microscopic image showing several cells with distinct nuclei and cytoplasm. The cells are arranged in a cluster, with some showing more detail than others. The background is a textured, slightly grainy gray.

Future

=

preserve & restore

Esophageal atresia

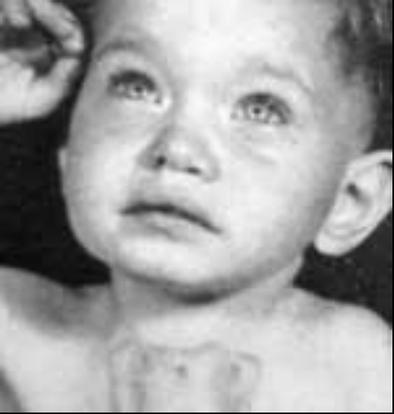

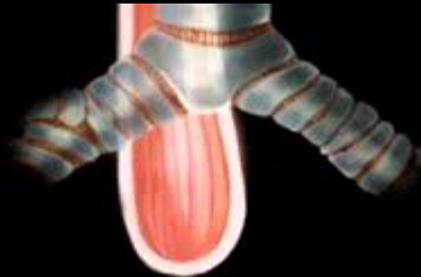

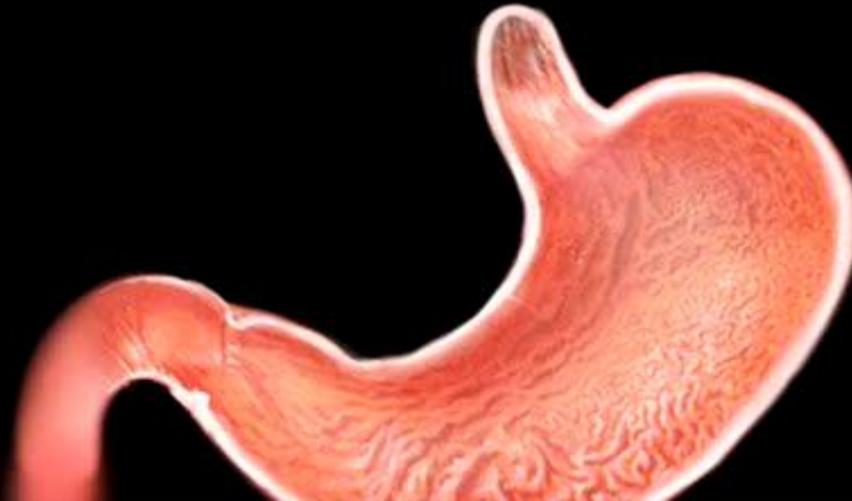

Endoscopic esophageal lengthening and
anastomotic techniques Surg Endosc 2011

Bilateral submucosal endoscopic lengthening myotomies

ircad

Endoscopic intasphincteric injection of muscle- derived cells

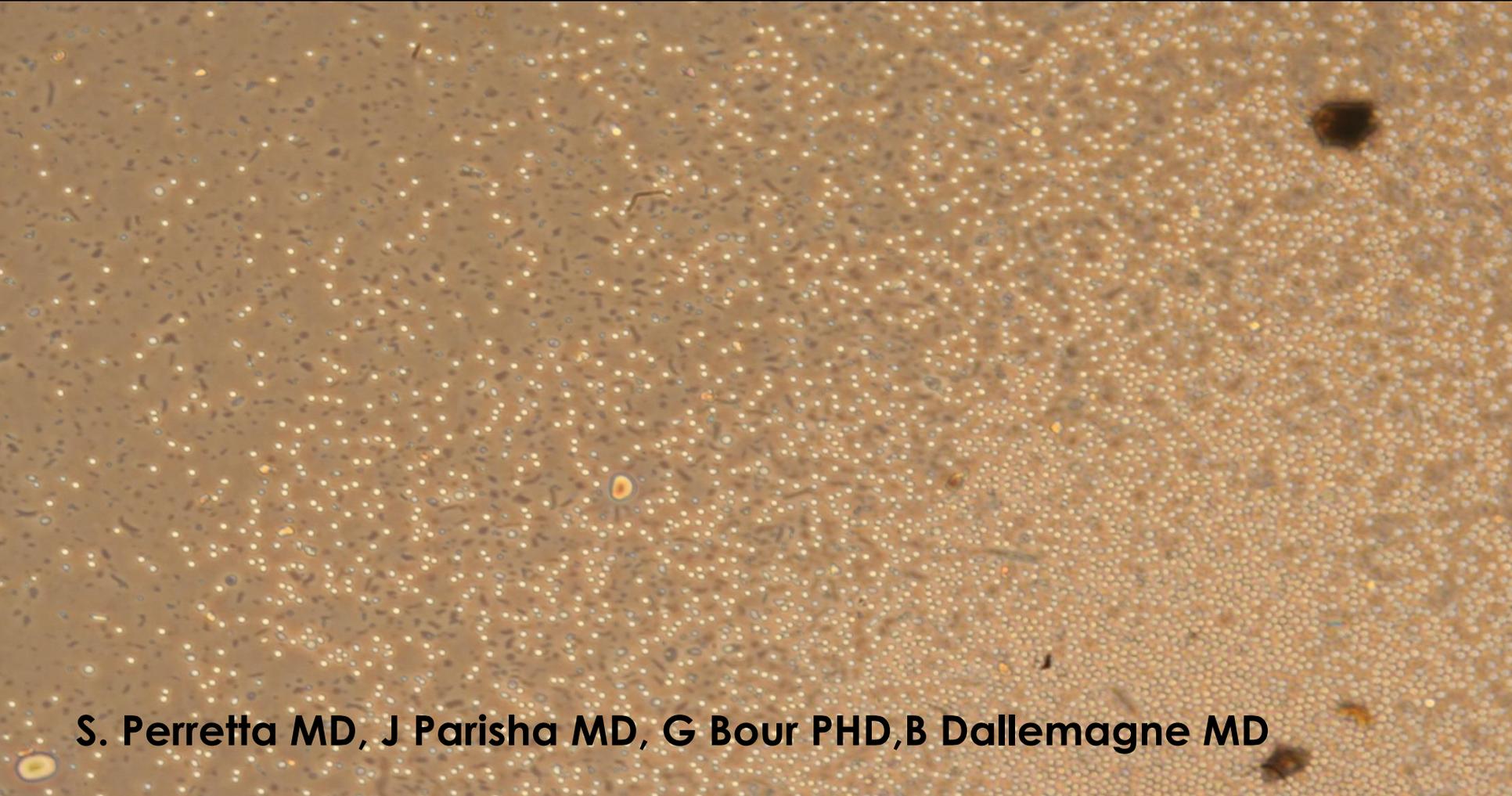

S. Perretta MD, J Parisha MD, G Bour PHD, B Dallemagne MD

Endoscopic smooth cell sampling



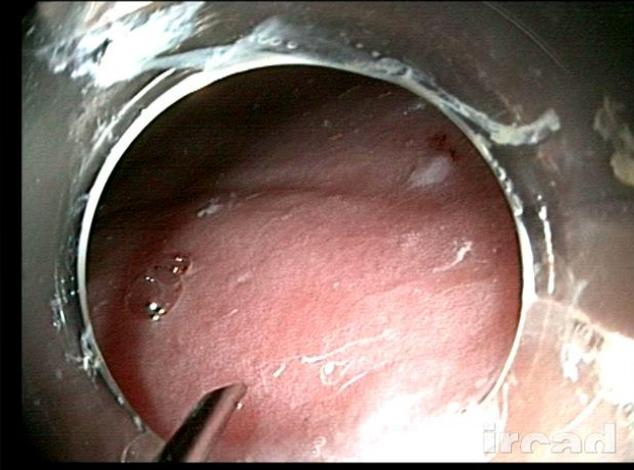

Stomach



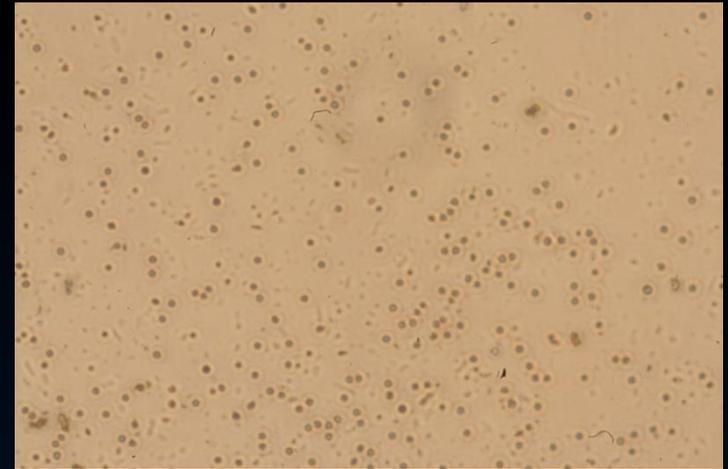

1 week



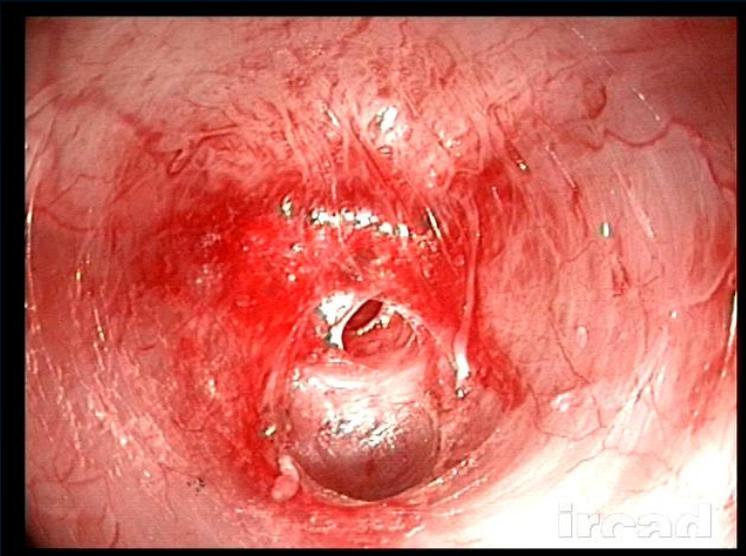

Esophagus

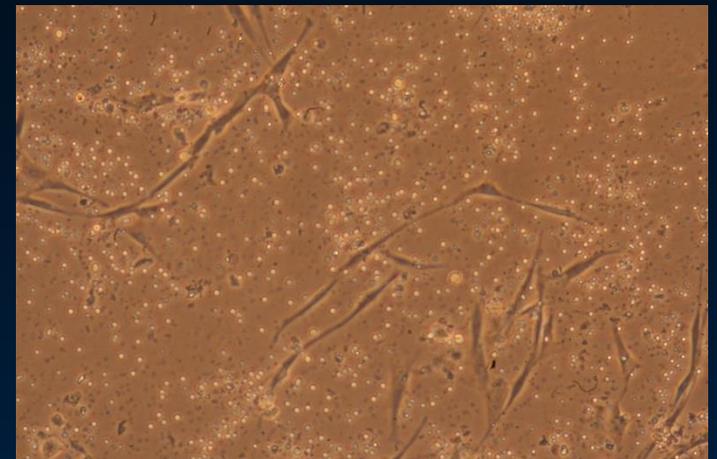

2 weeks

Surgery, gaining much from the general advance of knowledge, will be rendered both knife**LESS** and blood**LESS**.—

John Hunter, Surgeon, London, England, 1762

« The knife man »
by Wendy Moore



*Research for the sake of science is good,
research for the sake of humanity is divine*

B. E. S. T

www.ircad.fr/students

B E S T E D U C A T I O N A L
M E T H O D

BUSINESS, ENGINEERING, & SURGICAL TECHNOLOGIES



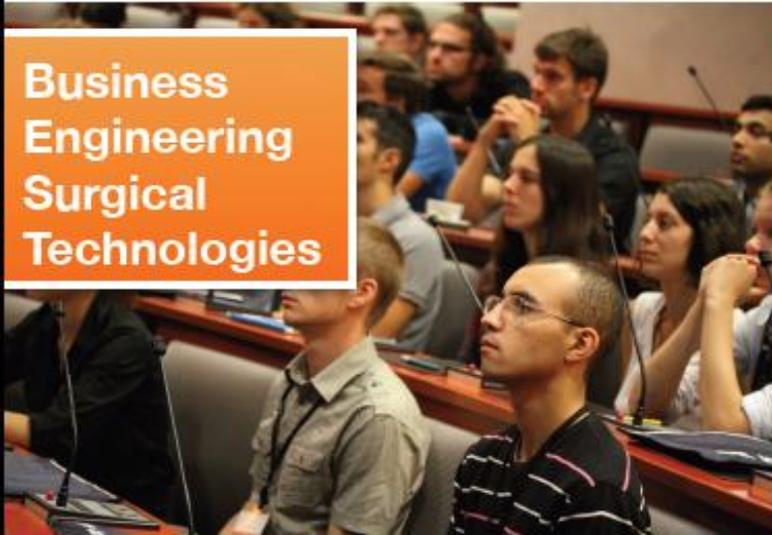

Business
Engineering
Surgical
Technologies



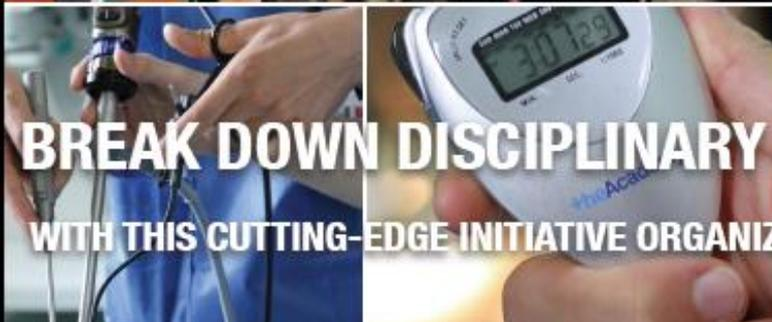

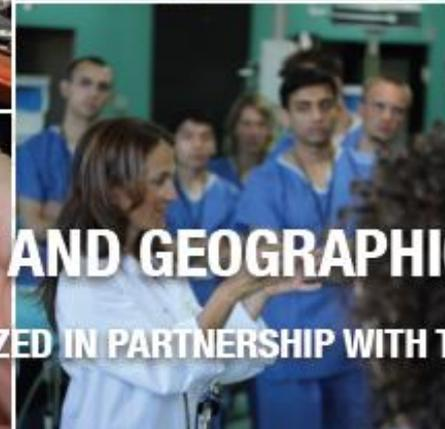

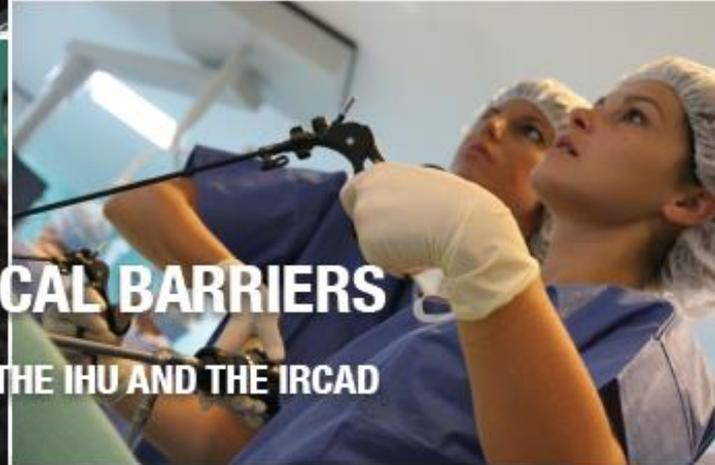

BREAK DOWN DISCIPLINARY AND GEOGRAPHICAL BARRIERS
WITH THIS CUTTING-EDGE INITIATIVE ORGANIZED IN PARTNERSHIP WITH THE IHU AND THE IRCAD